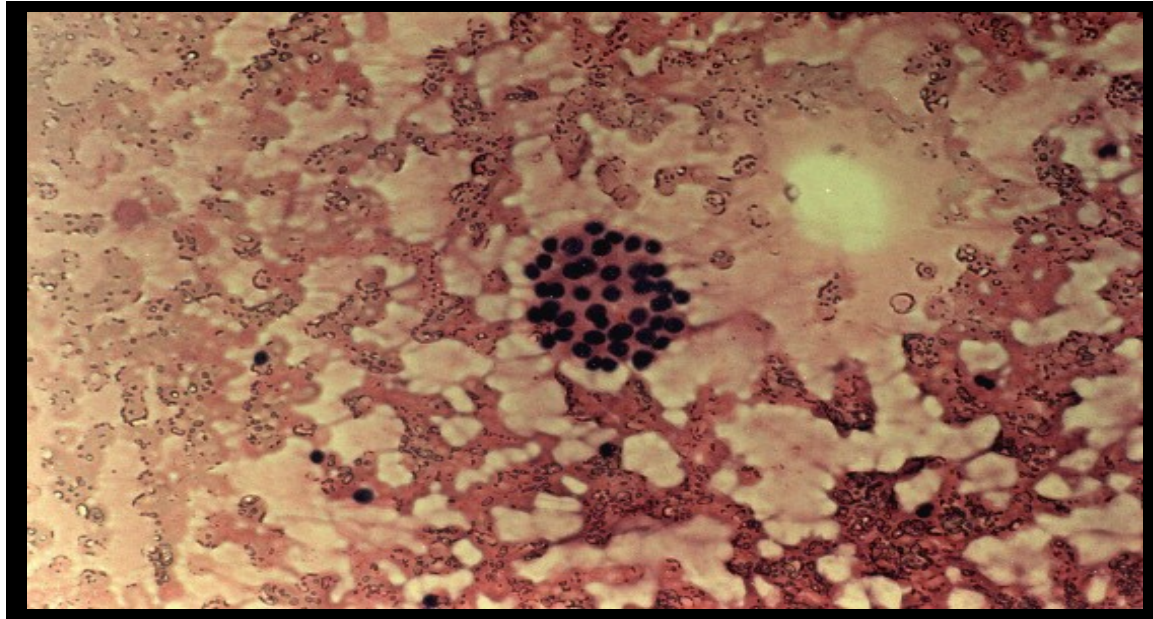
(Picture (1) : Focus of benign follicular epithelium – Pap stain (X 40



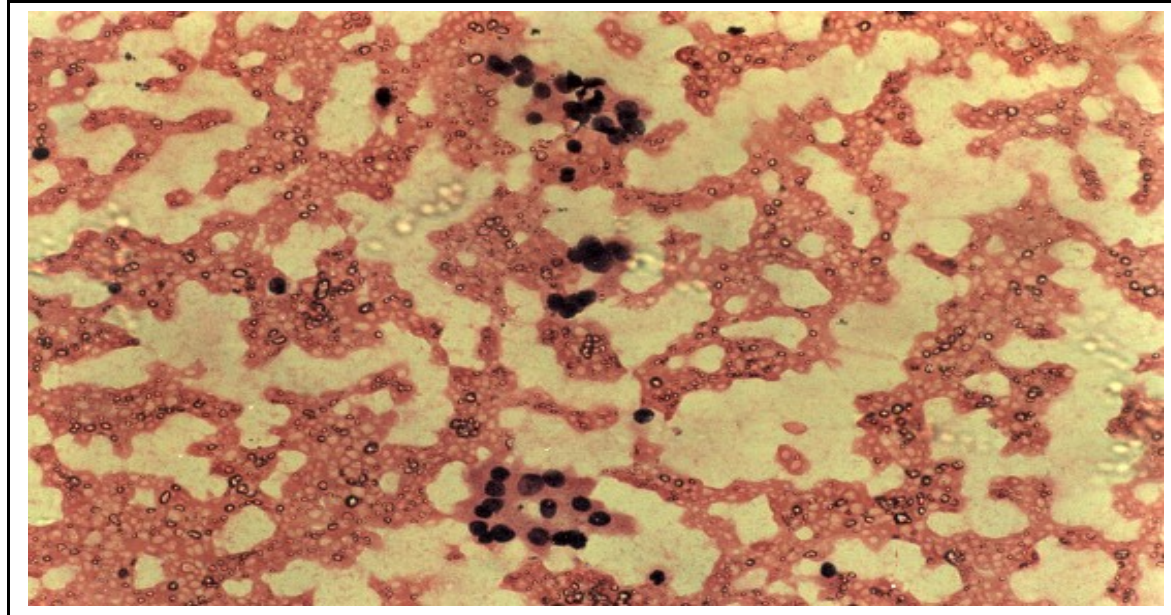

(Picture (2) : Focus of benign follicular epithelium – H &E stain (X 40



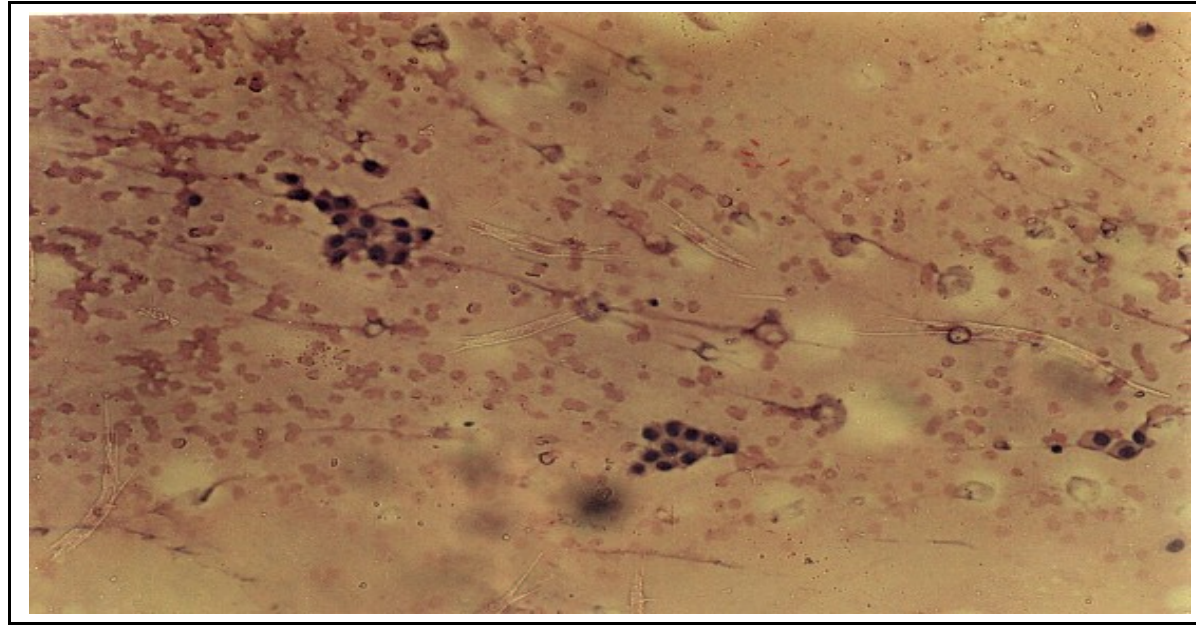

(Picture (3): Focus of benign follicular epithelium – MGG stain (X 40



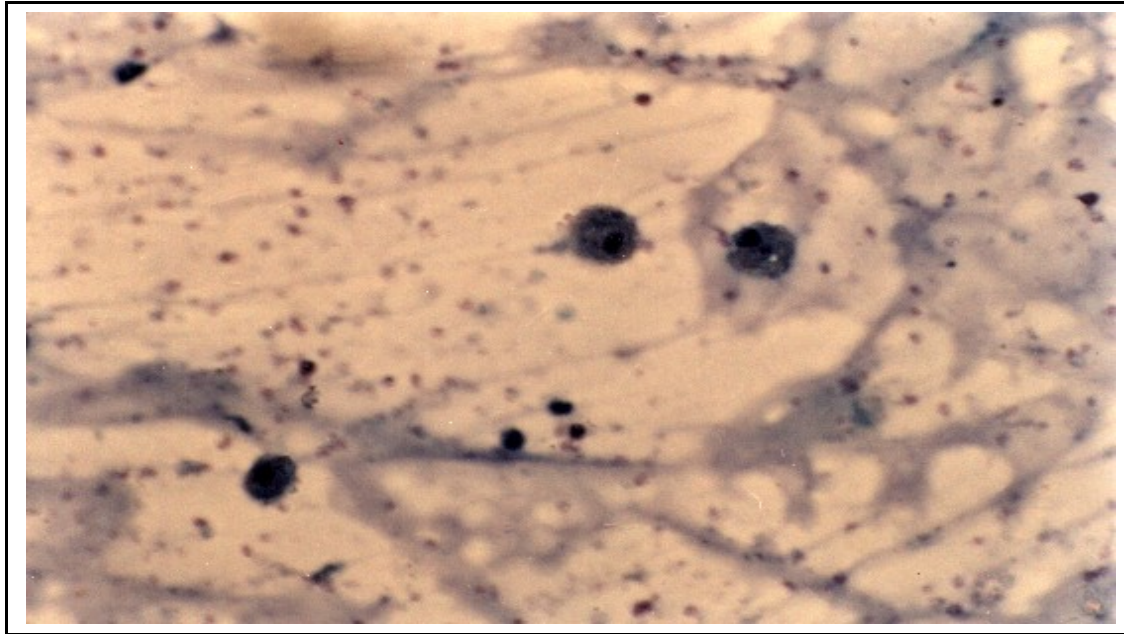

(Picture (4): Foamy macrophage – Pap stain (X 40



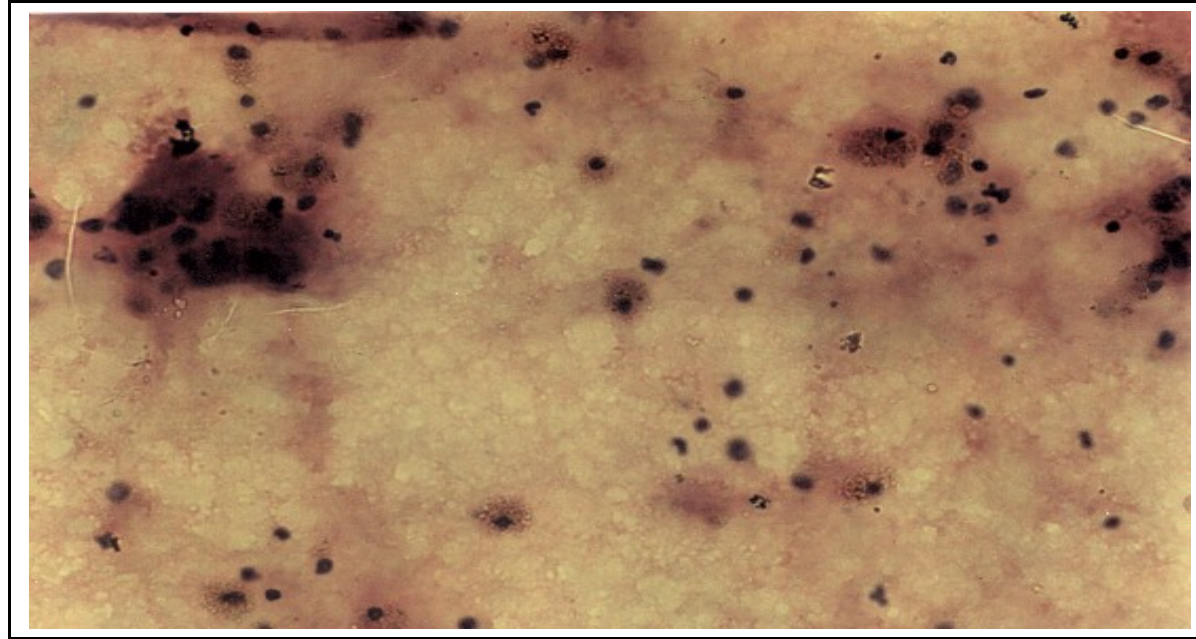

(Picture (5): Foamy macrophage – H & E stain (X 40



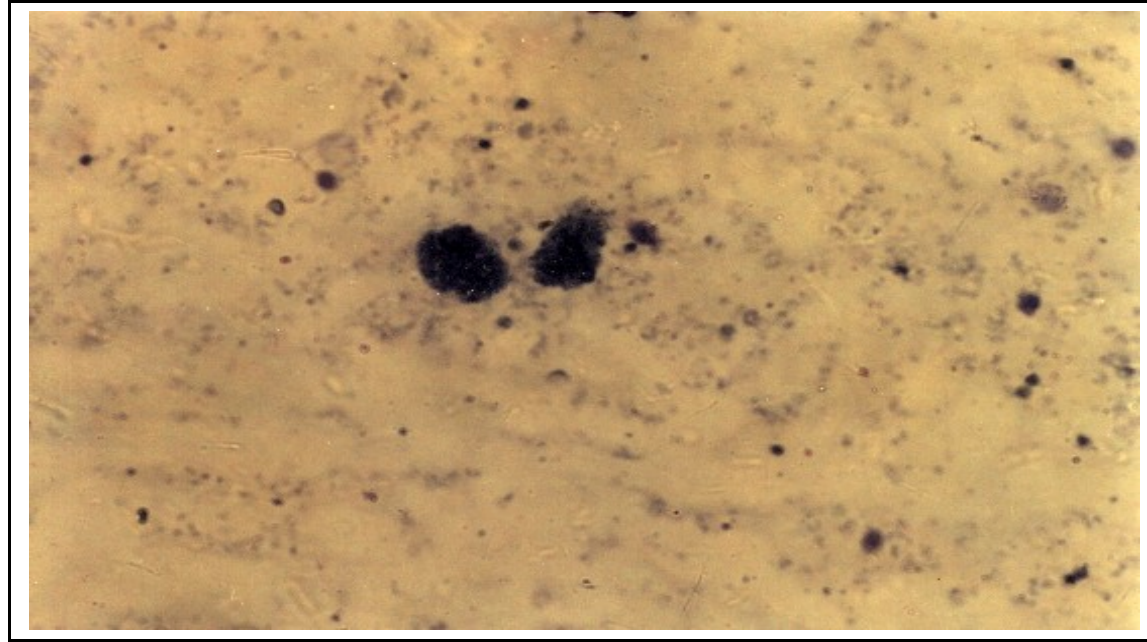

(Picture (6): Foamy macrophage – MGG stain (X 40



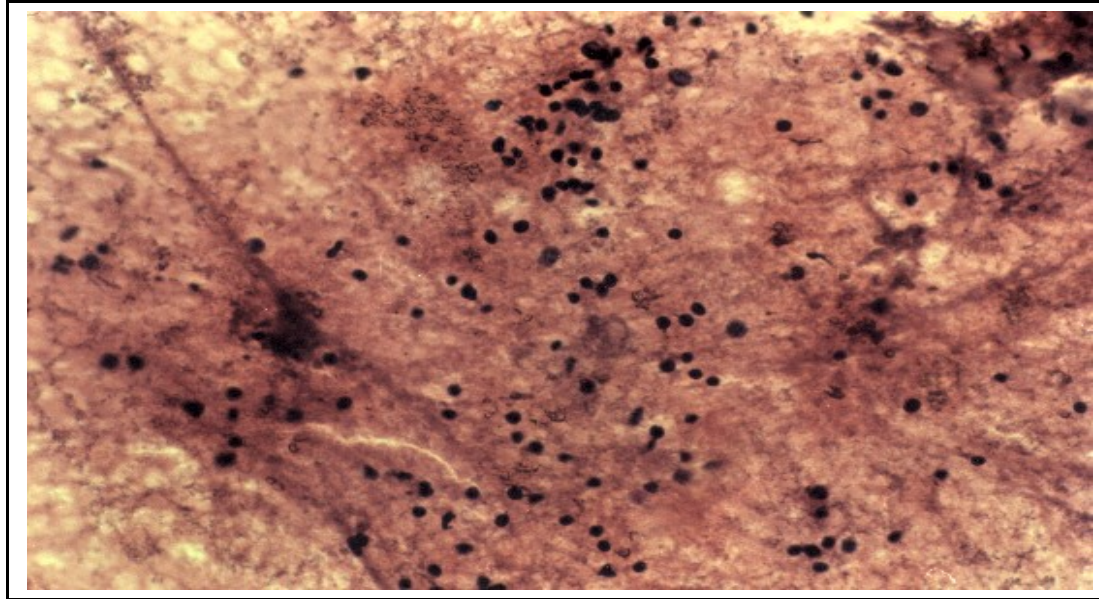

(Picture (7): Thyroiditis – Pap stain (X 40



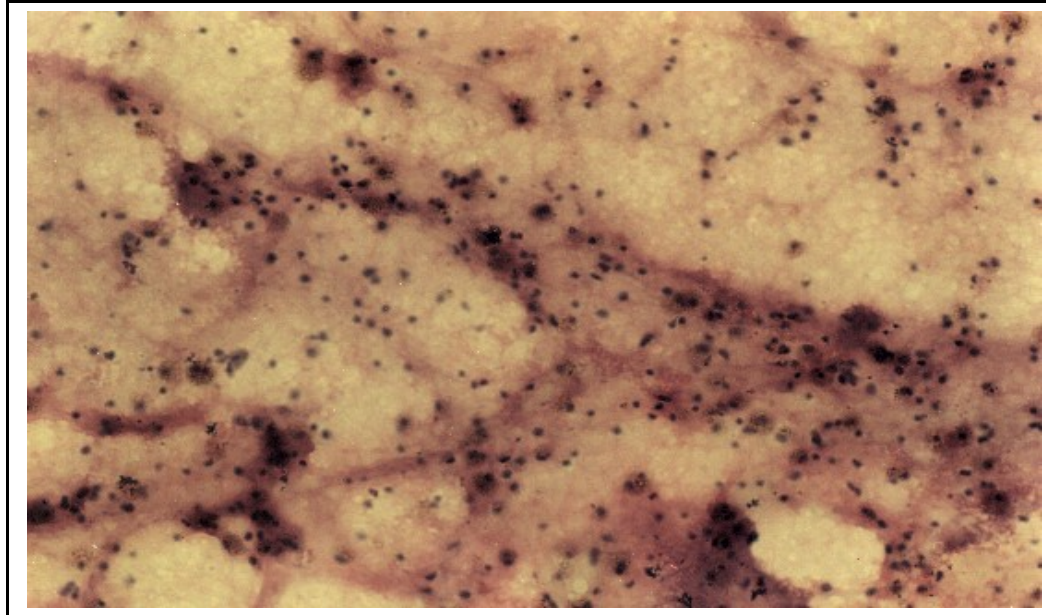

(Picture (8): Thyroiditis – H & E stain (X 10



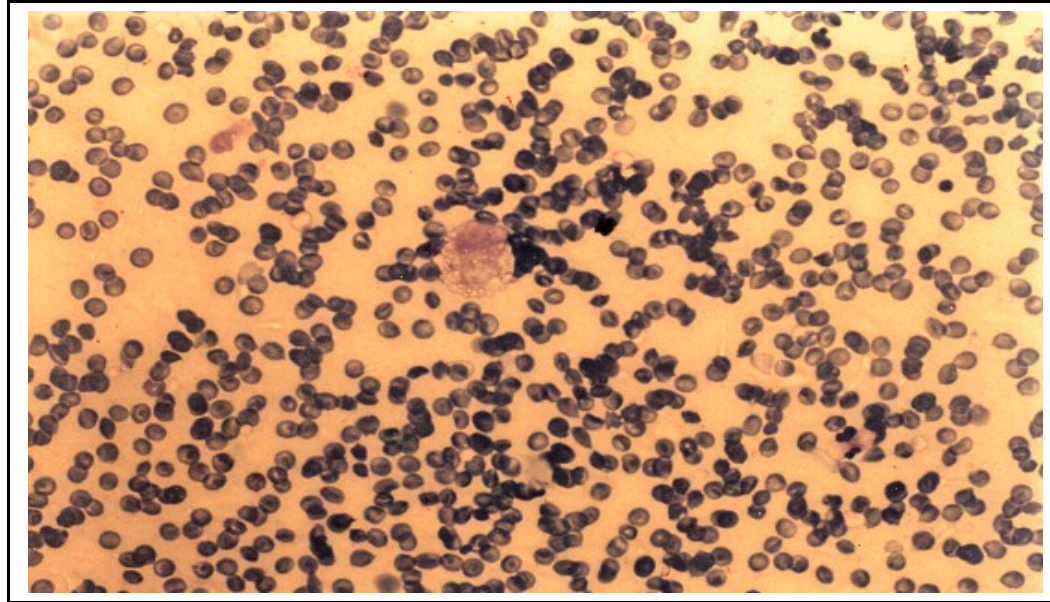

(Picture (9): Thyroiditis – MGG stain (X 40



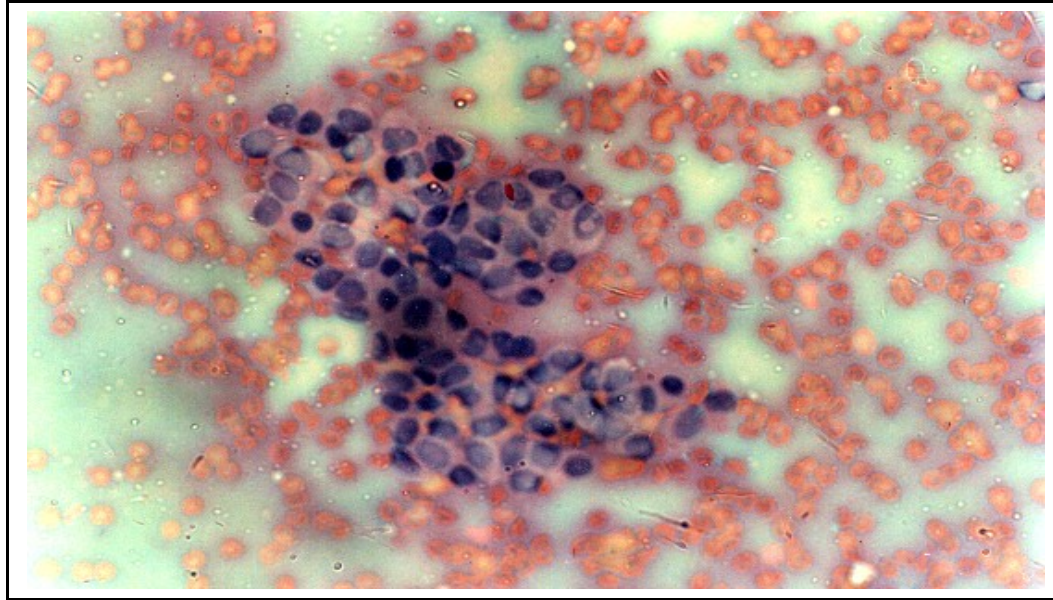

(Picture (10): Benign hyperplasia – Pap stain (X 40



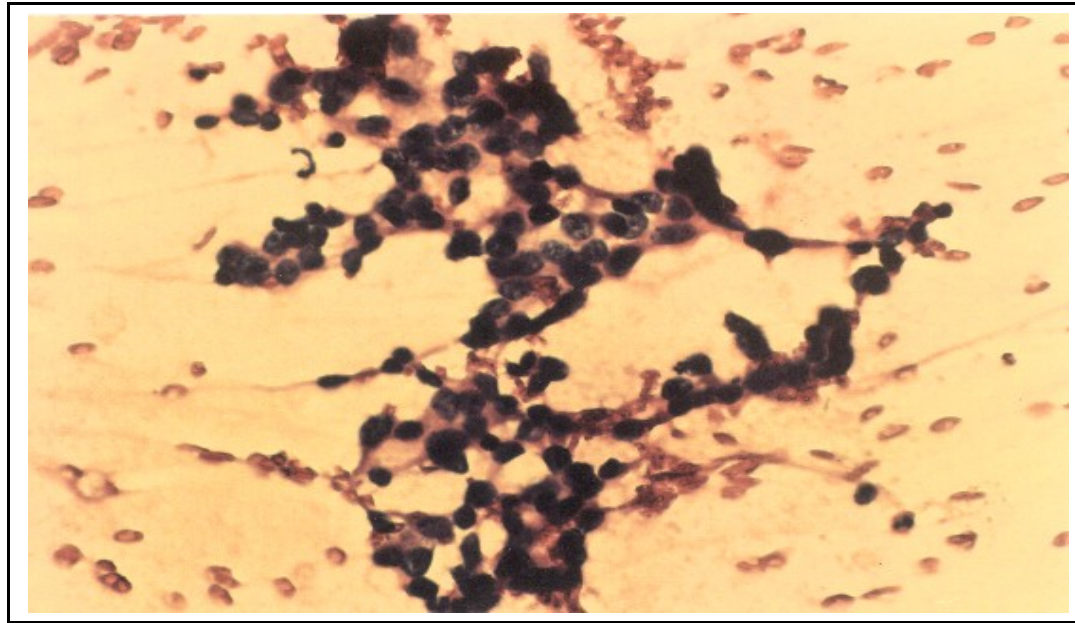

(Picture (11): Benign hyperplasia– H & E stain (X 40



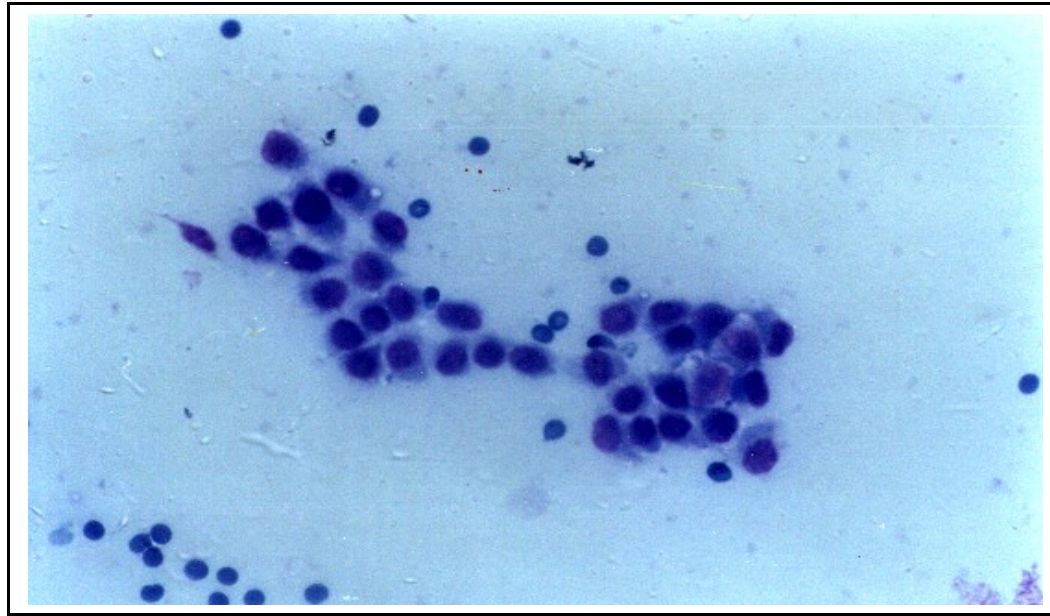

(Picture (12): Benign hyperplasia – MGG stain (X 40



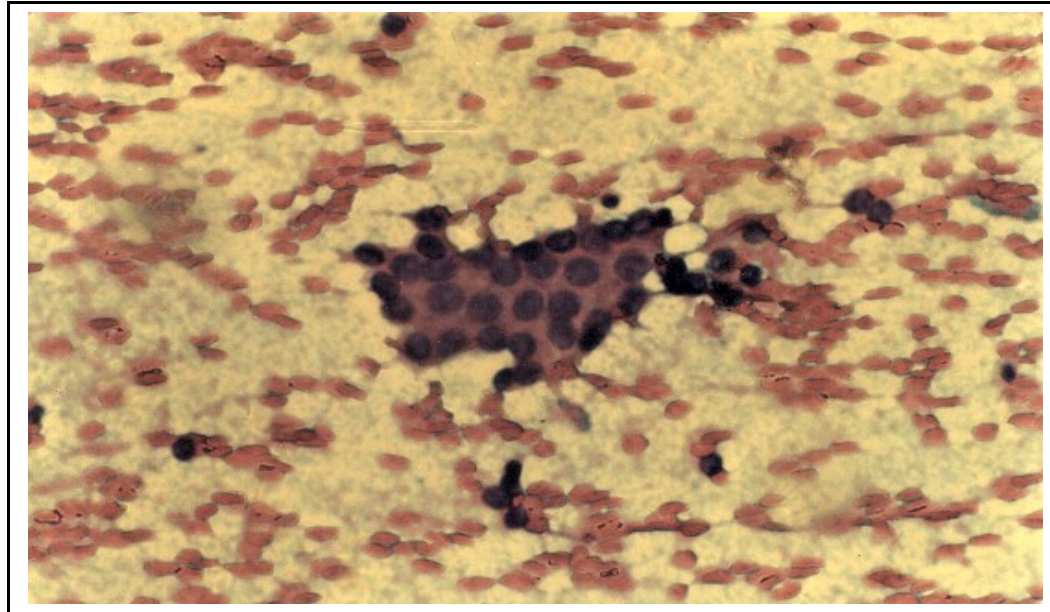

(Picture (13): Carcinoma of thyroid – Pap stain (X 40



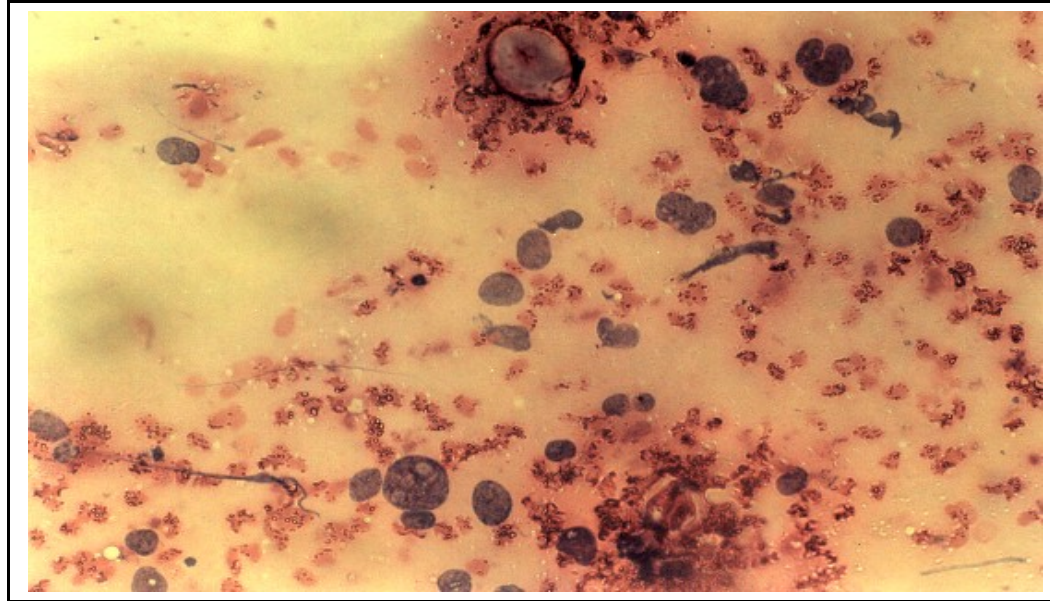

(Picture (14): Carcinoma of thyroid – H & E stain (X 40



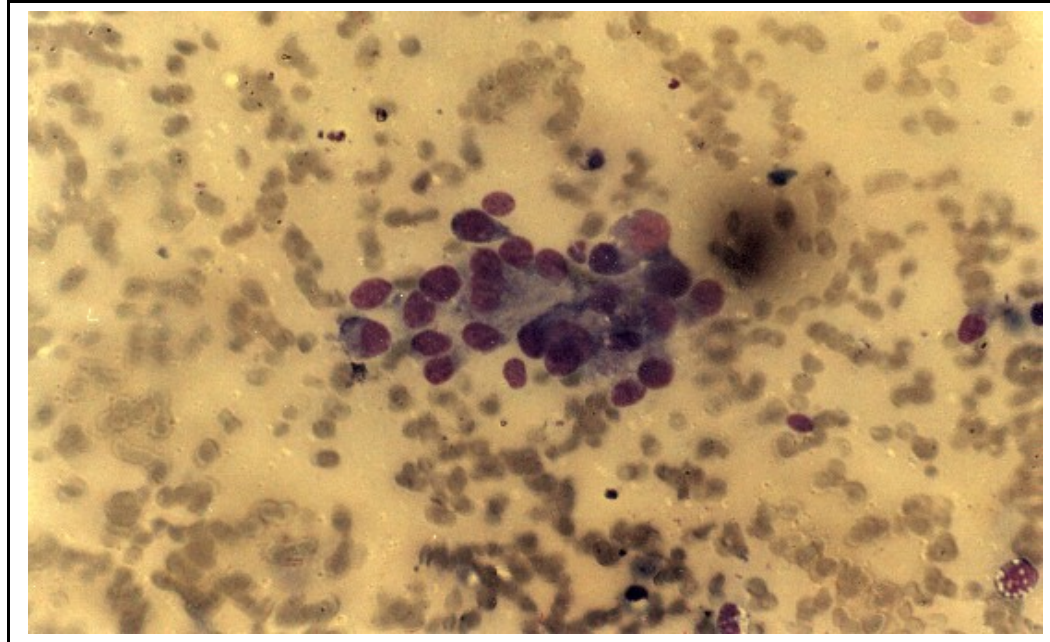

(Picture (15): Carcinoma of thyroid – MGG stain (X 40