**Paget's Disease ( Osteoporosis circumscripta )**



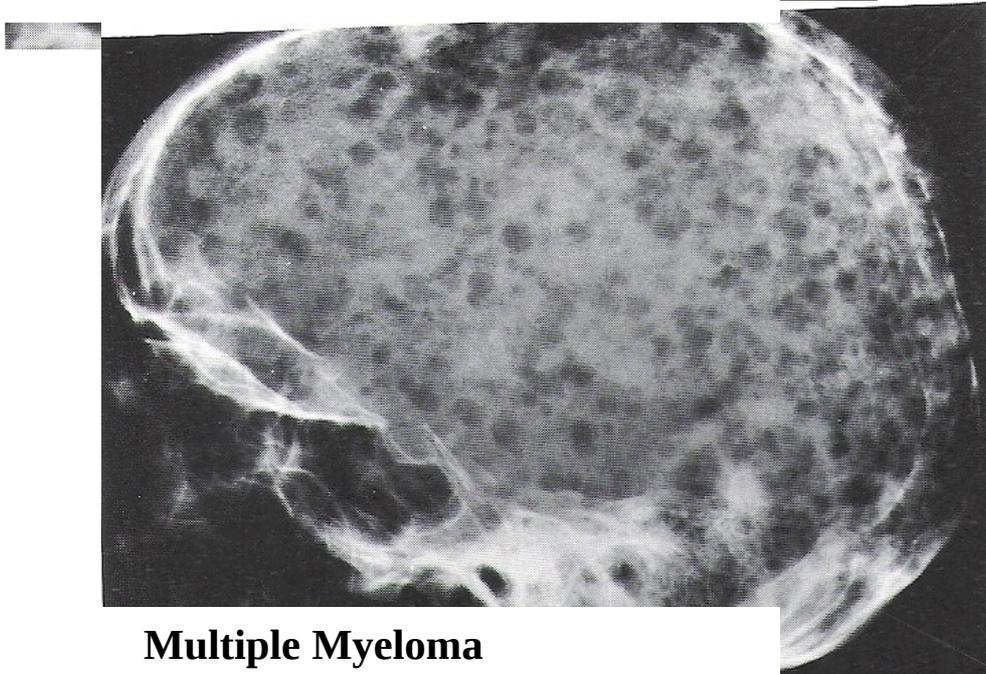

**Multiple Myeloma**



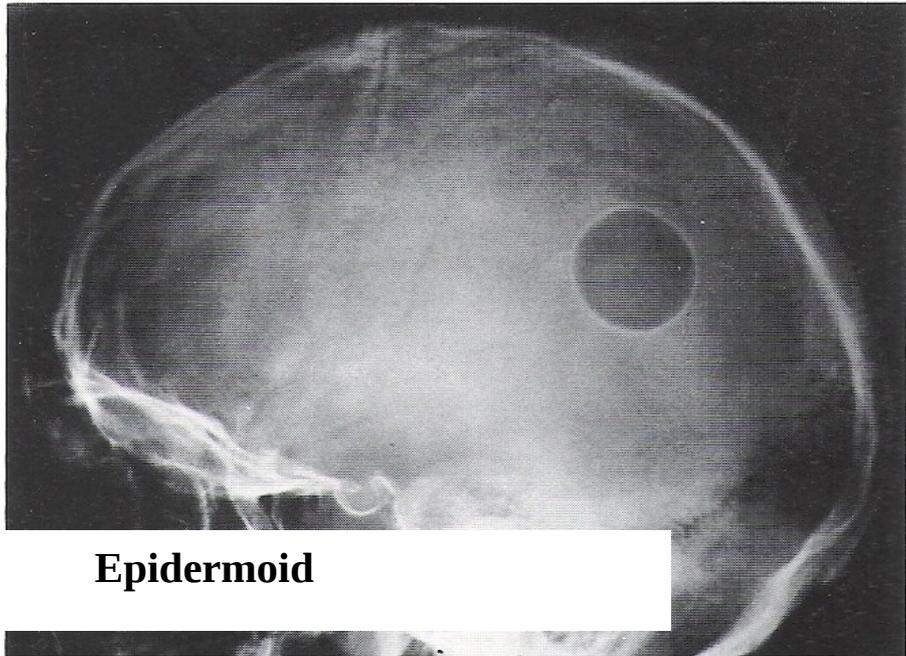

**Epidermoid**



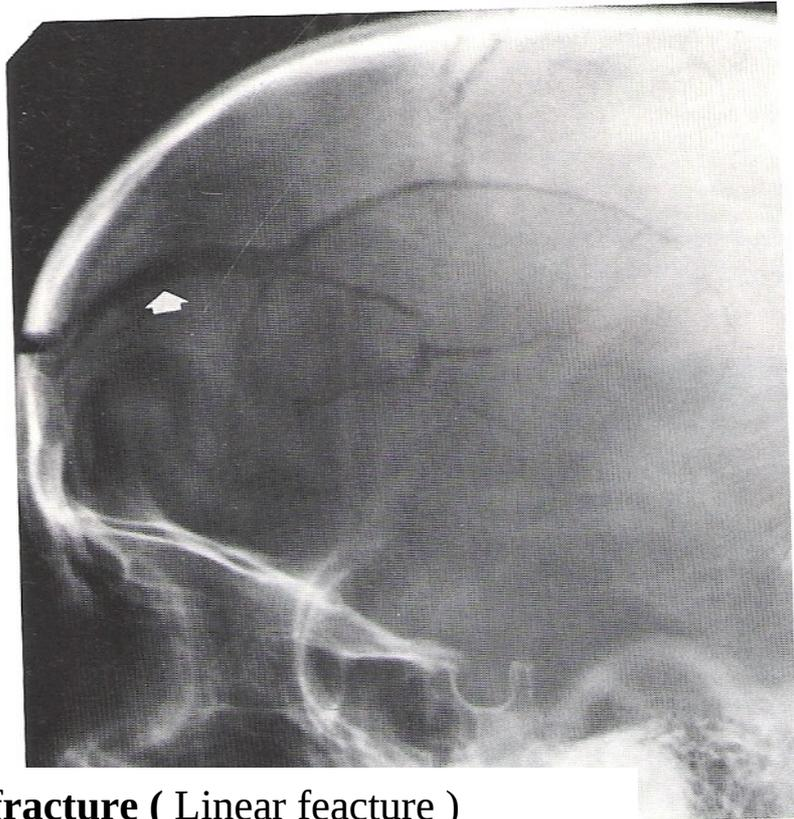

**Skull fracture ( Linear fracture )**



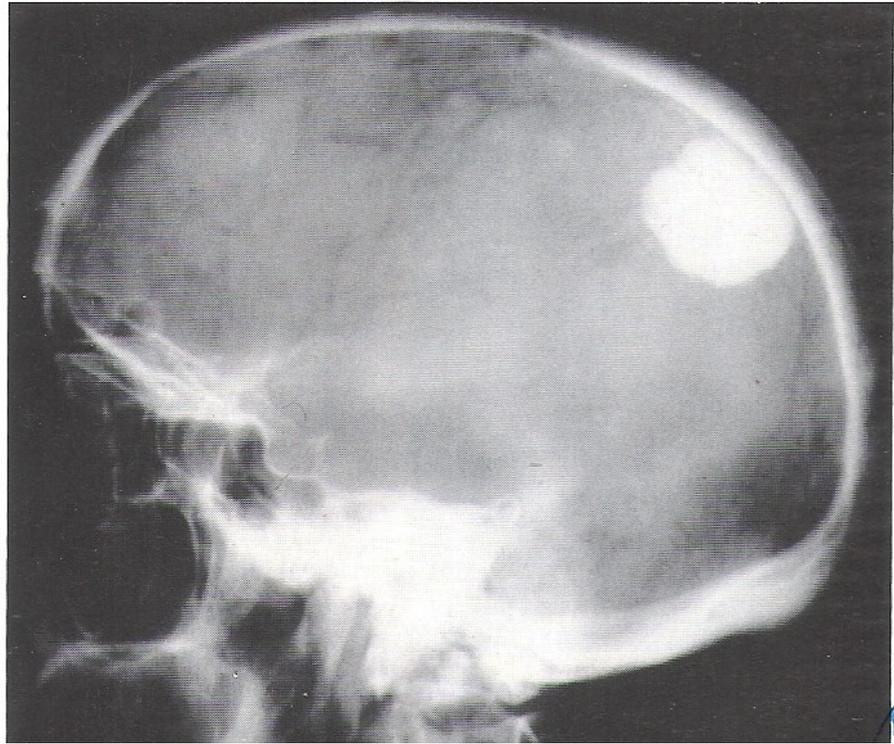

**Parietal meningioma**

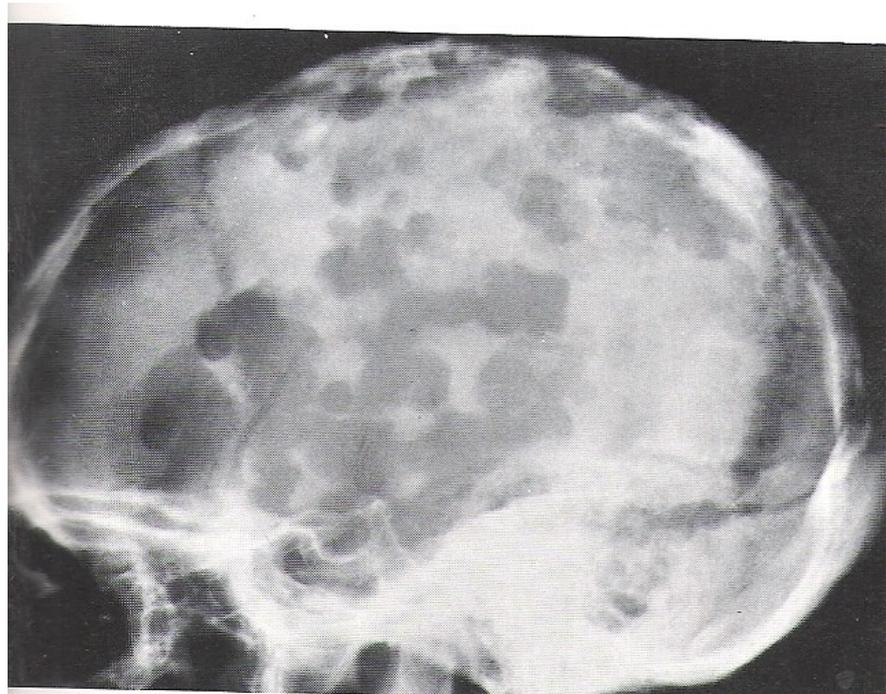

**Osteomyelitis**



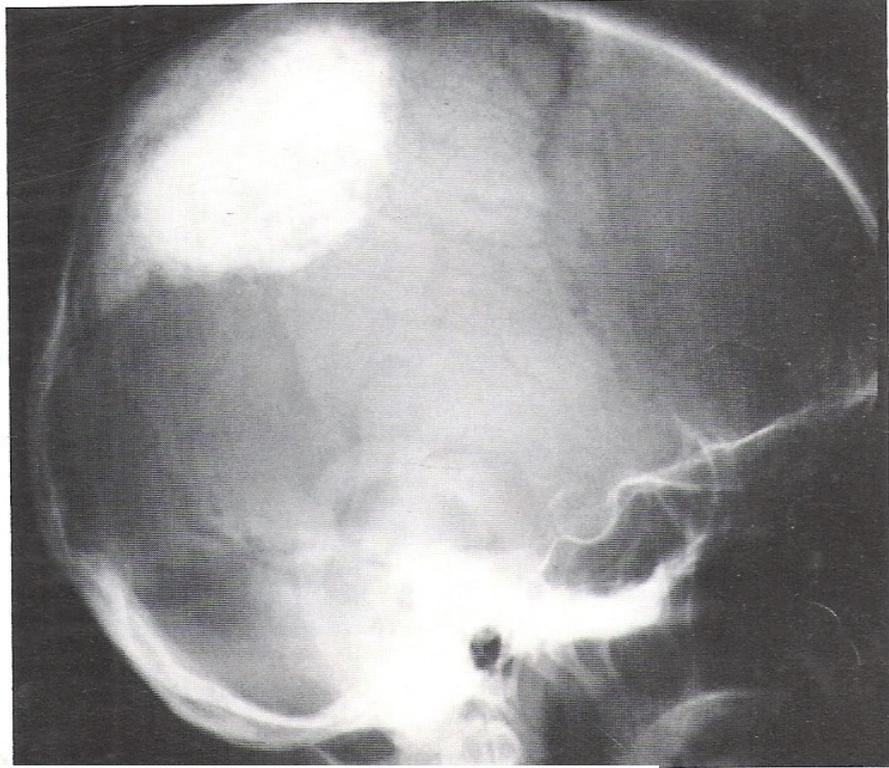

B

**Meningioma (lateral view )**

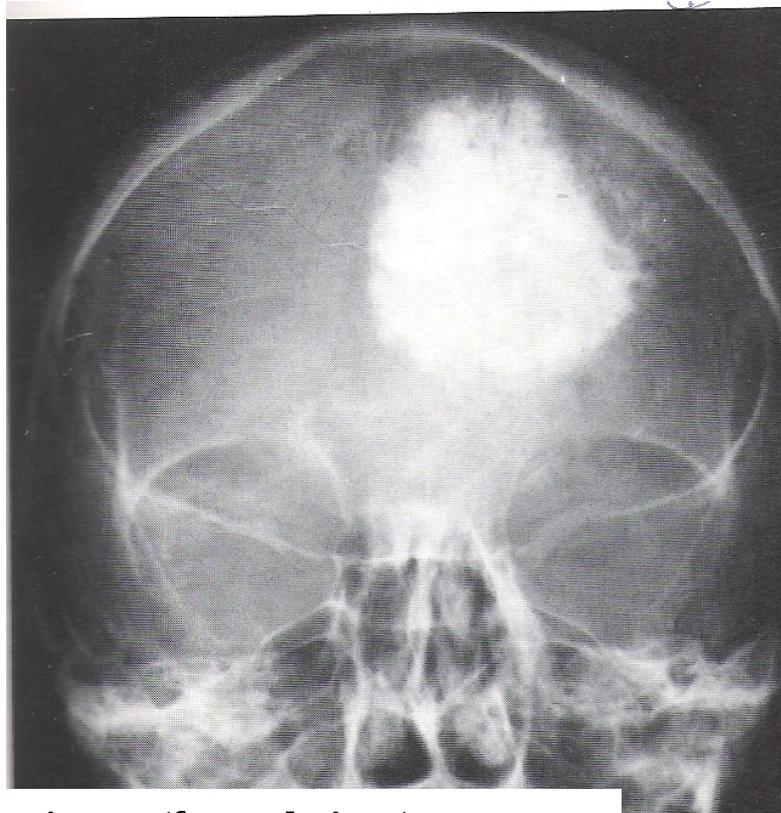

**Meningioma (frontal view )**

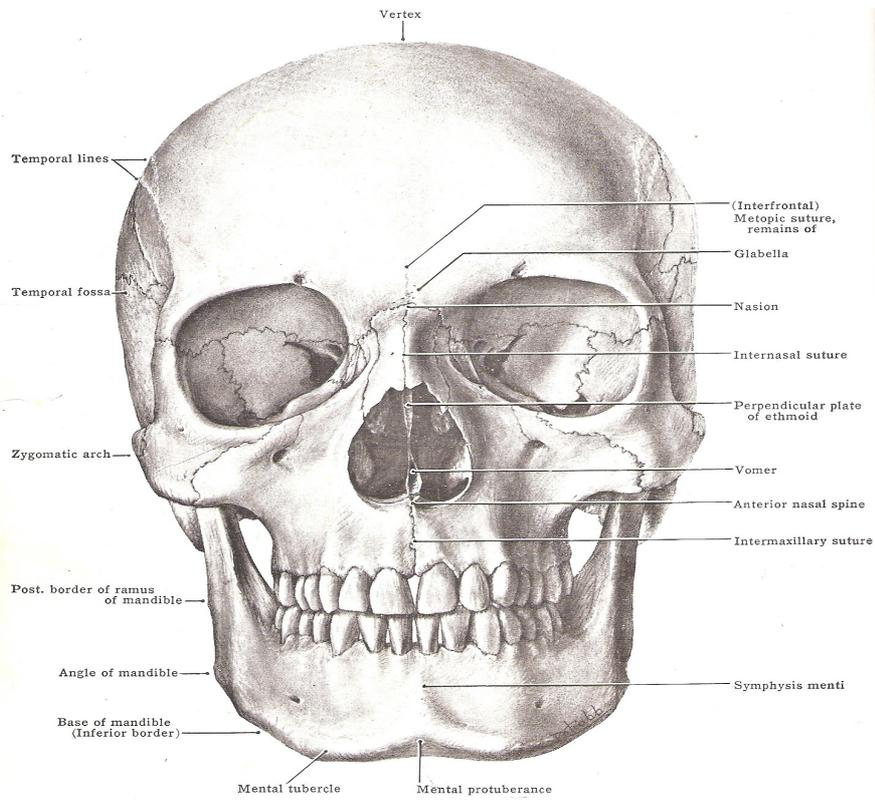

7-4 SKULL, FRONT VIEW (NORMA FRONTALIS)



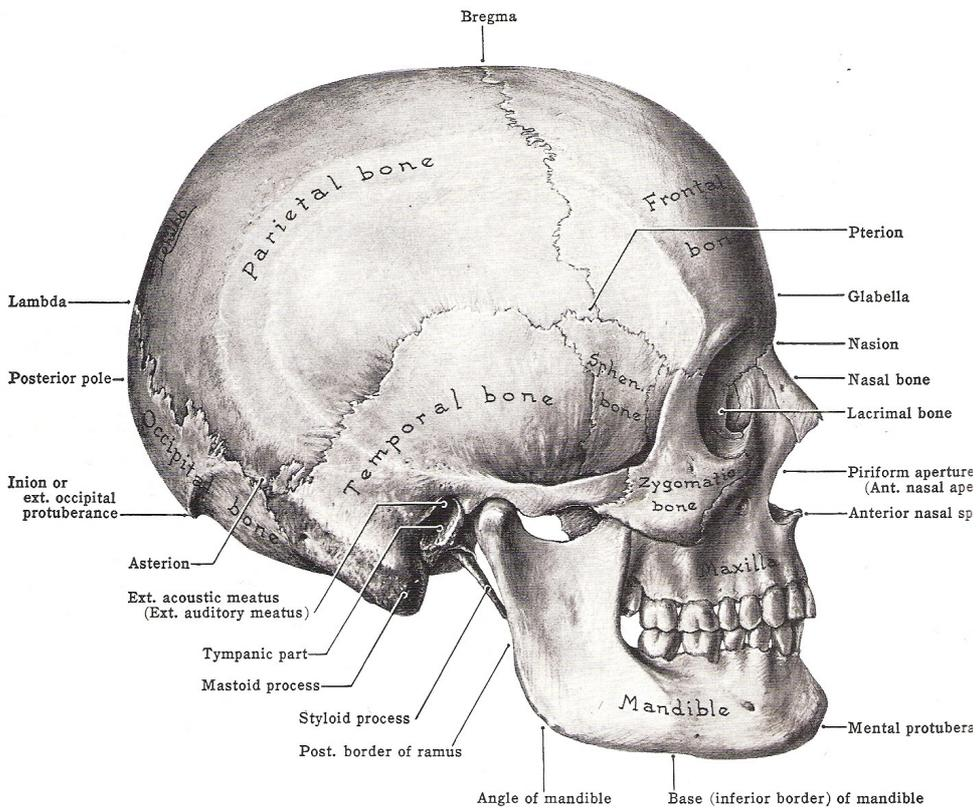

7-6 SKULL, FROM THE SIDE (NORMA LATERALIS)



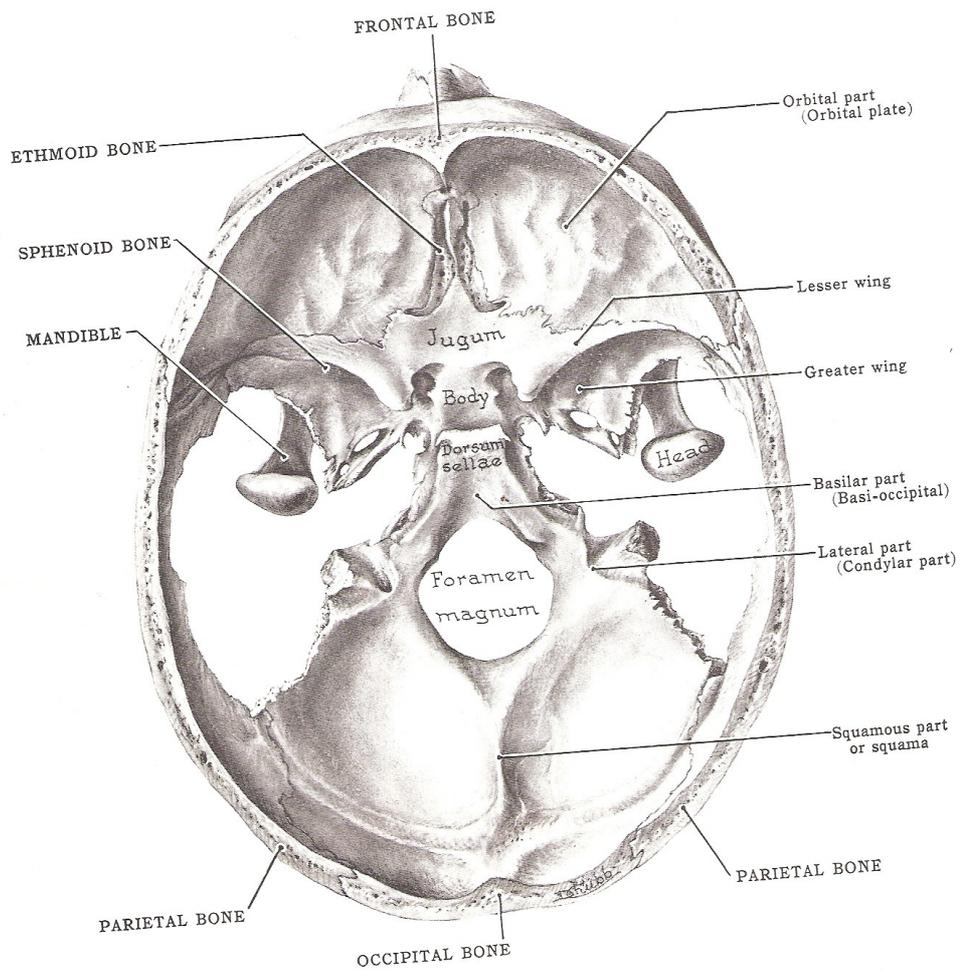

Interior of the base of the skull



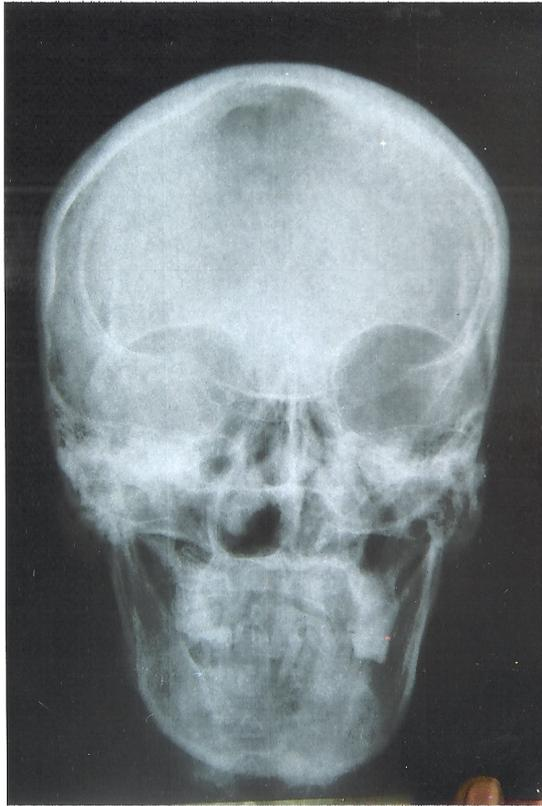

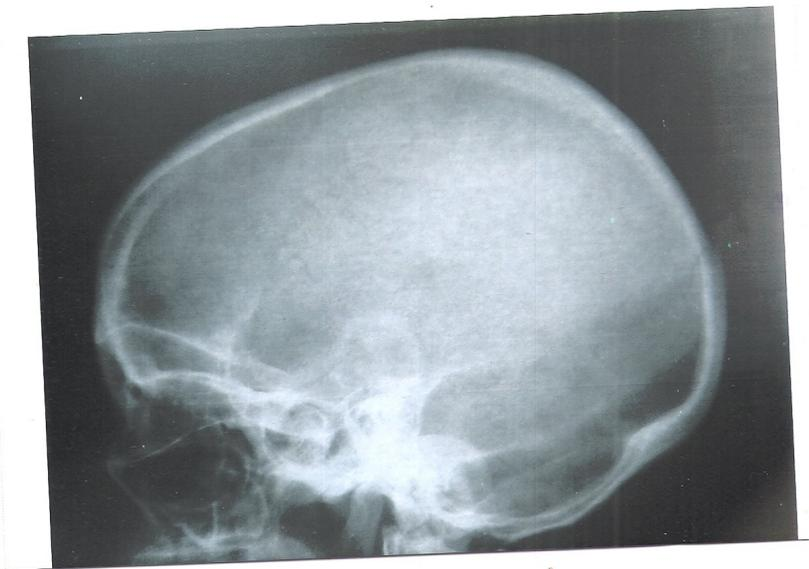

**[Fig 2-2-2]**