



Image1: Benign colorectal Tissues Showing membranous expression of β -catenin

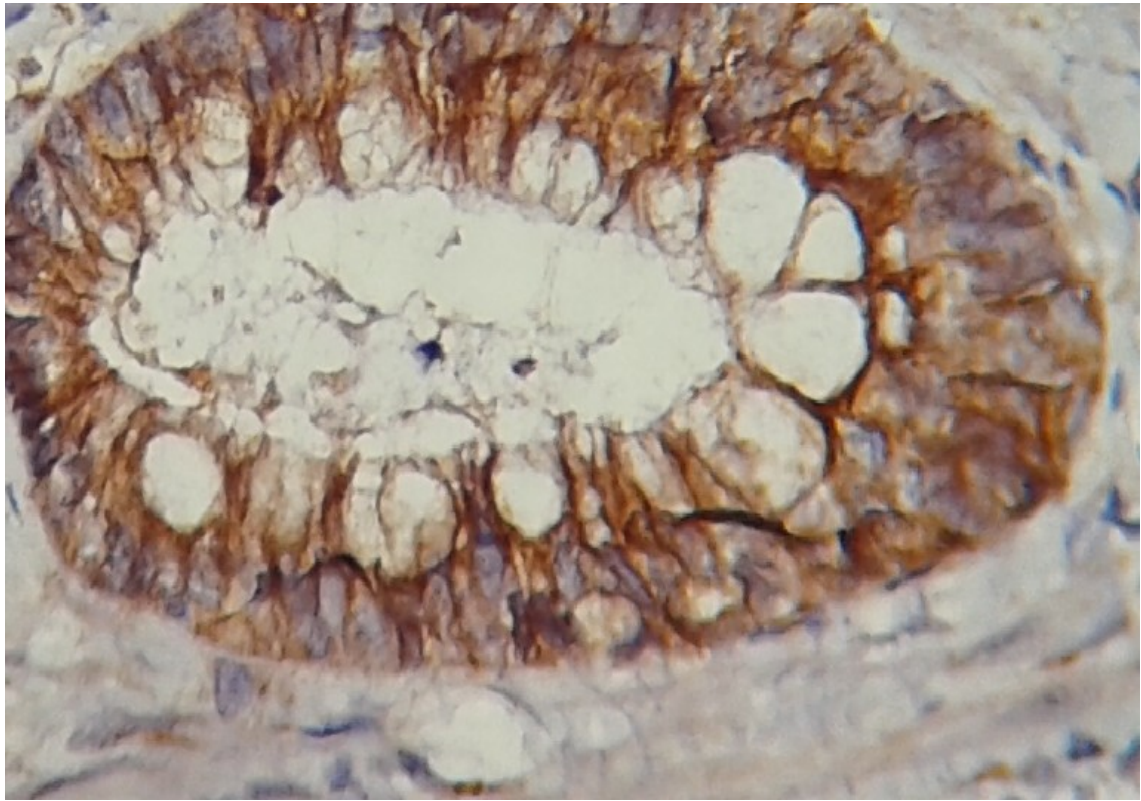

Image 2: polyp showing membranous/ cytoplasmic β -catenin.

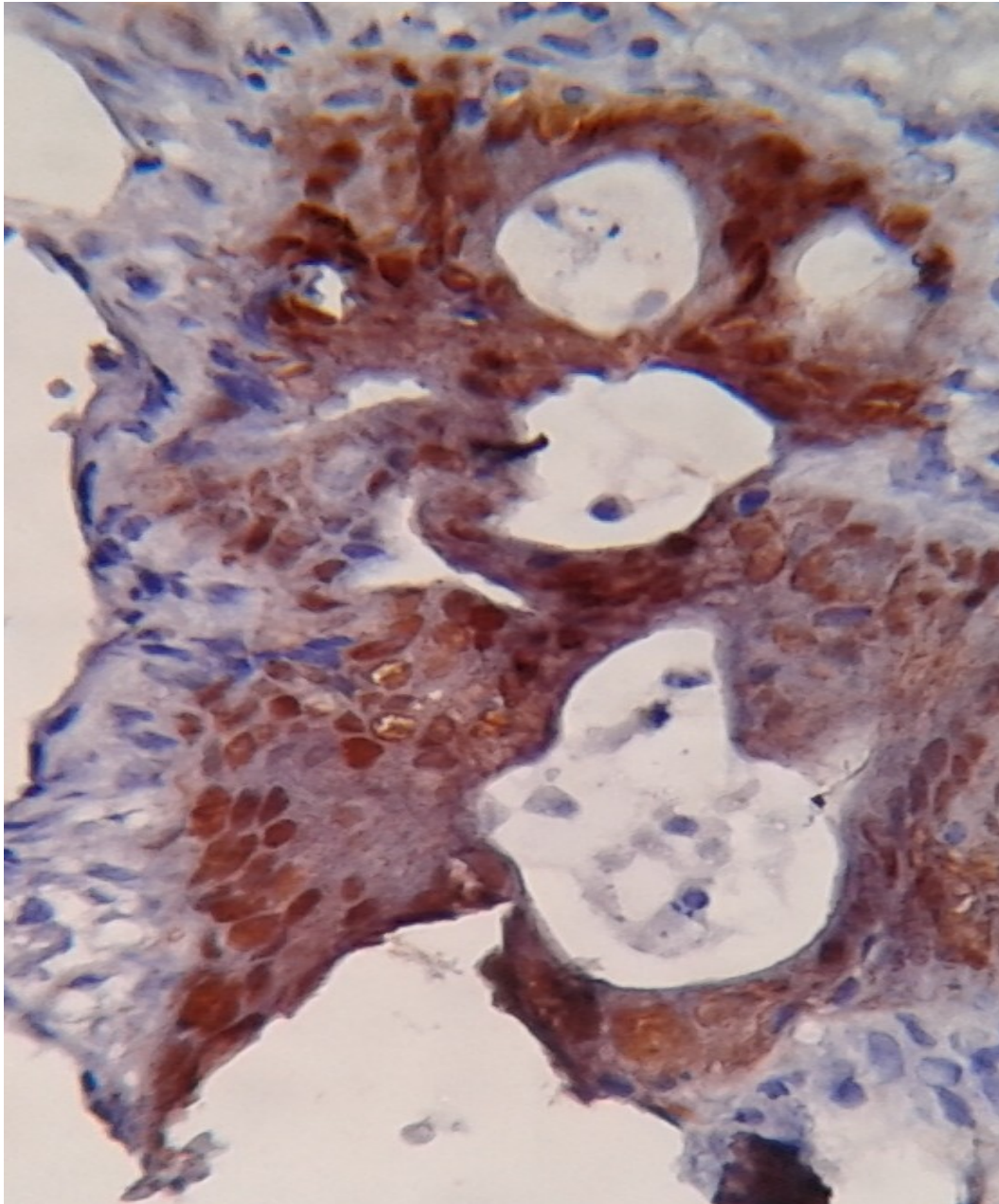

Image 3: Malignant colon tissue expressing nuclear β -catenin