

APPENDIX

Sudan university of Science and Technology

College of graduate studies

Data collection sheet

<i>NO</i>	<i>Gender</i>	<i>Age</i>	<i>Size of liver</i>	<i>Liver echogenicity</i>	<i>Liver texture</i>	<i>Degree of fatty changes</i>	<i>Diabetic or not</i>	<i>Cholesterol level</i>	<i>Portal size</i>	<i>BMI Heights</i>	<i>BMI Weights</i>
1											
2											
3											
4											
5											
6											
7											
8											
9											
10											

Appendix (B)



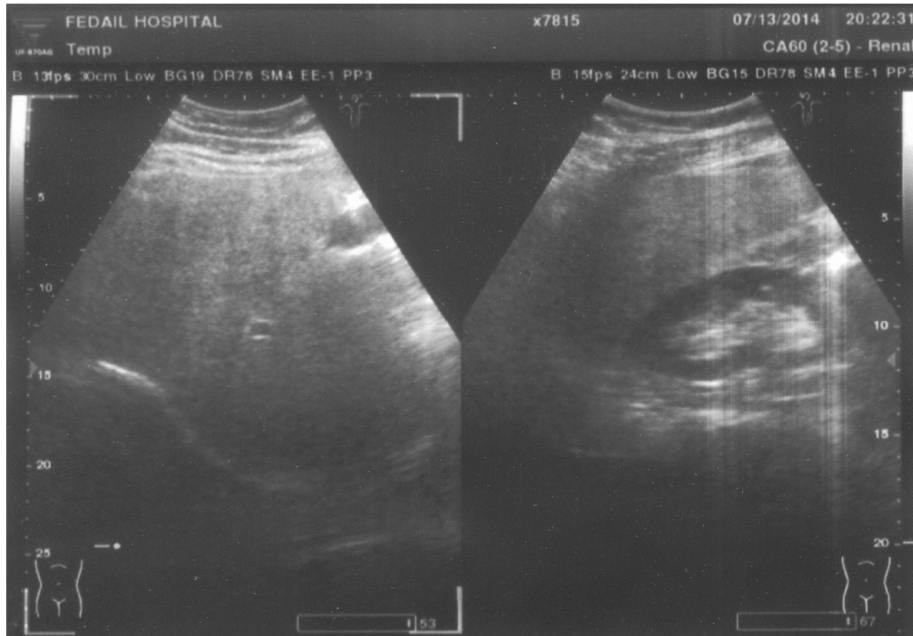

B(1) shows moderate fatty liver case (2).



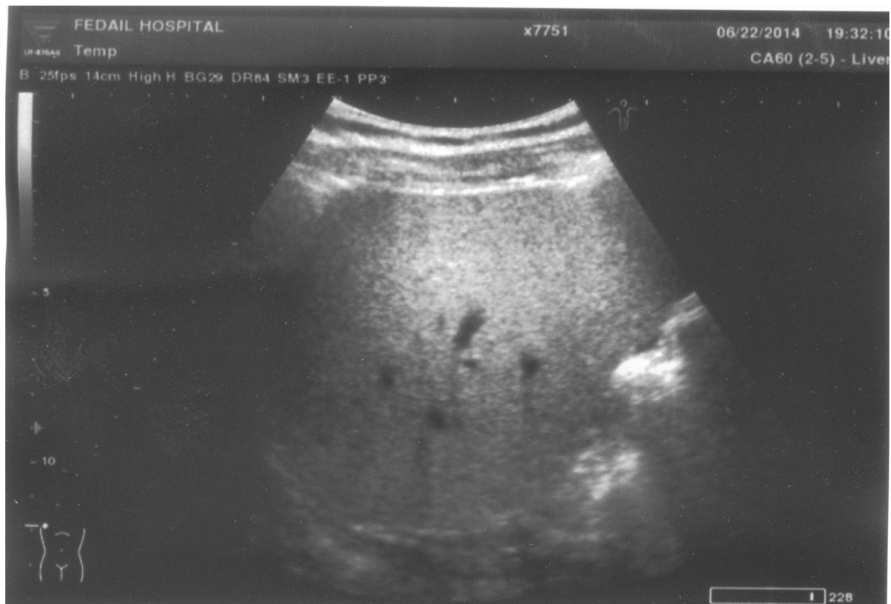

B (2) shows moderate fatty liver case (4).



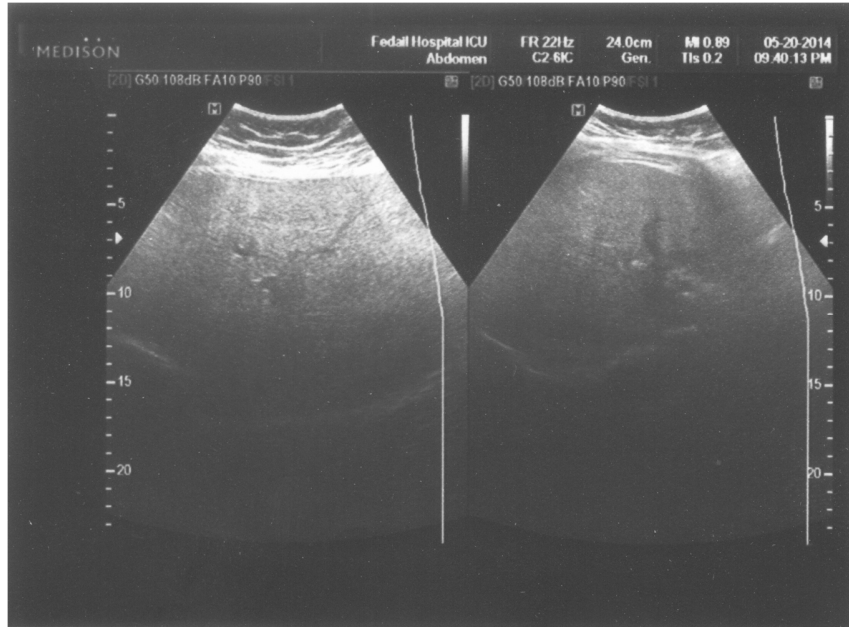

B (3) shows sever fatty liver case (3)



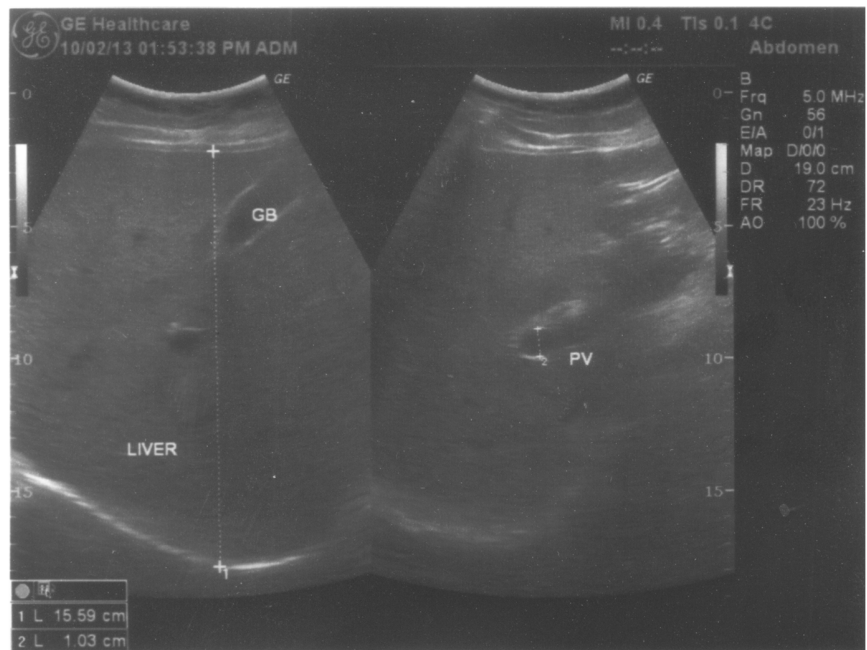

B (4) shows mild fatty liver case (1).



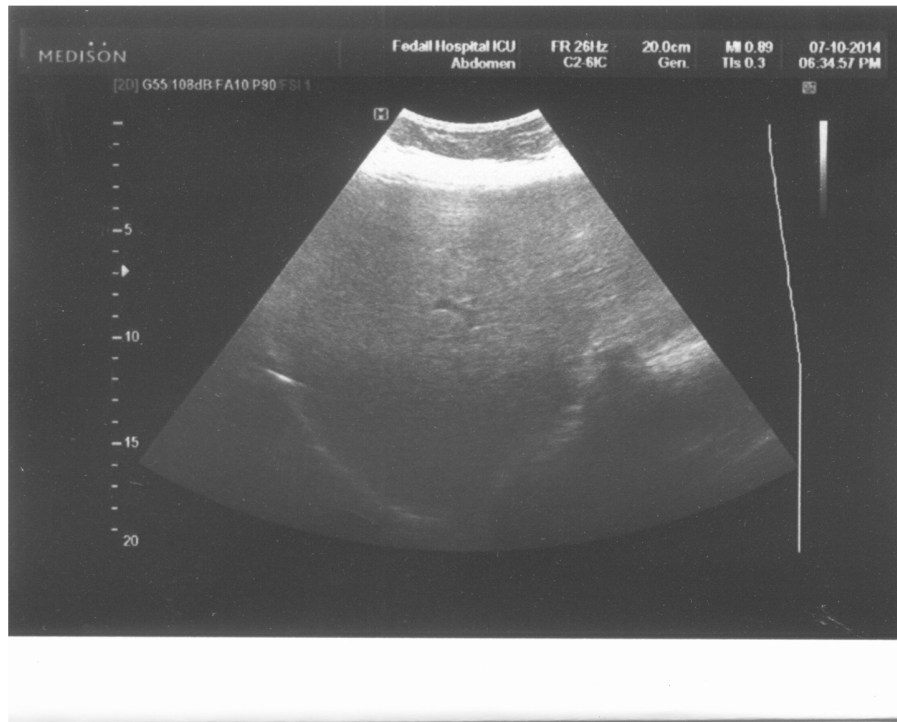

B (5) shows moderate fatty liver case (7).



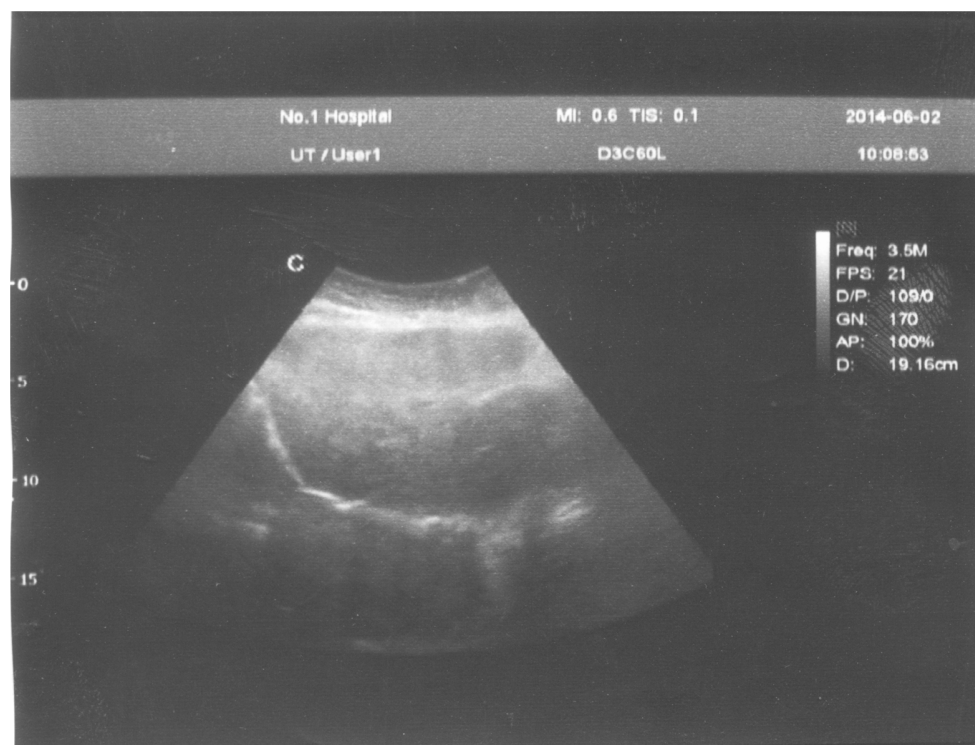

B (6) shows mild fatty liver case (5).



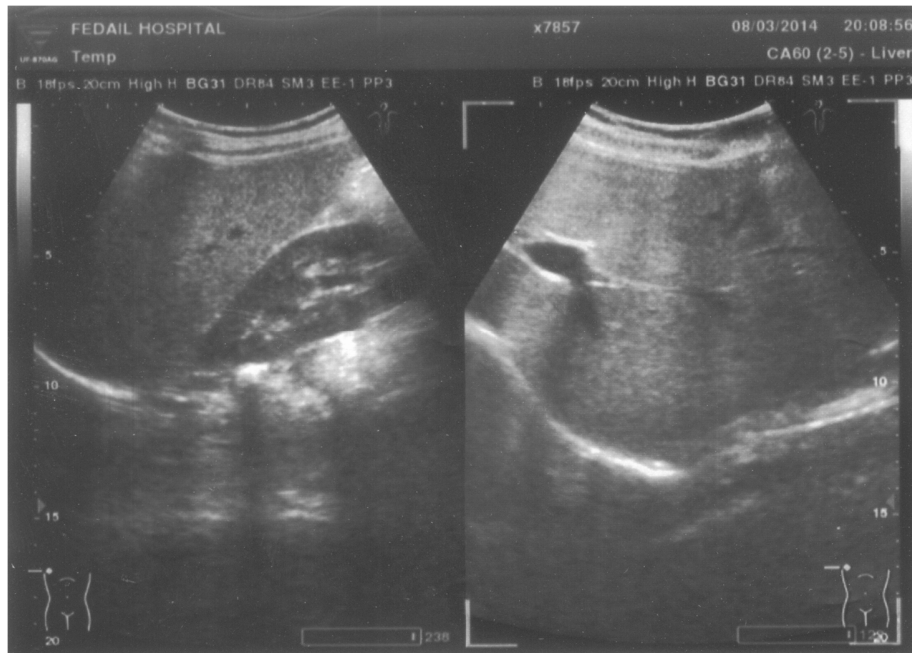

B (7) shows mild fatty liver case (11).



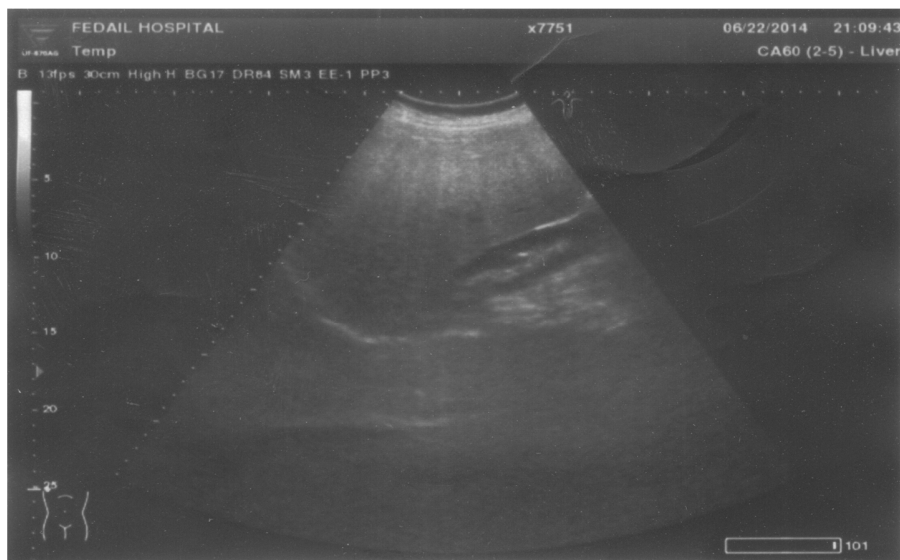

B (8) shows moderate fatty liver case (13).



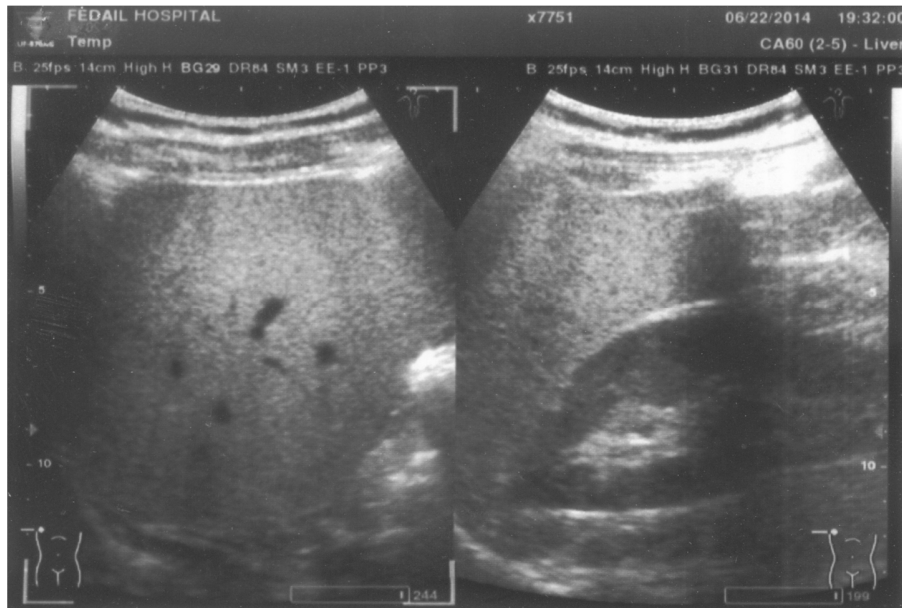

B (9) shows moderate fatty liver case (15).



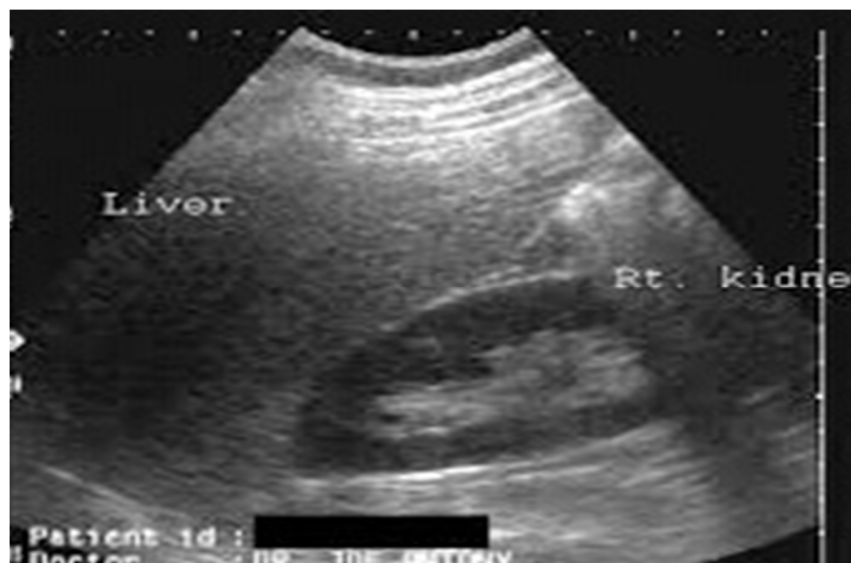

B (10) shows sever fatty liver case (20).



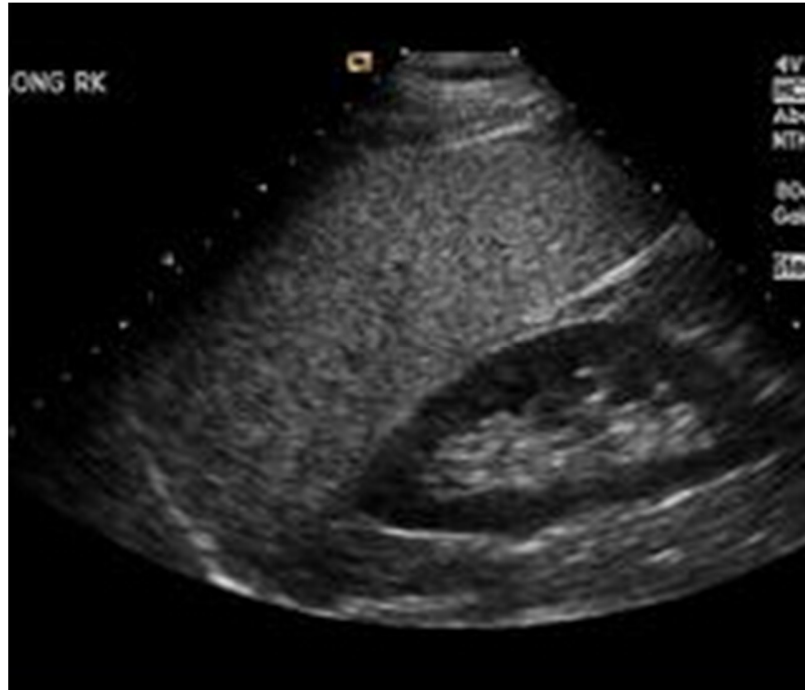

B (11) shows mild fatty liver case (24).



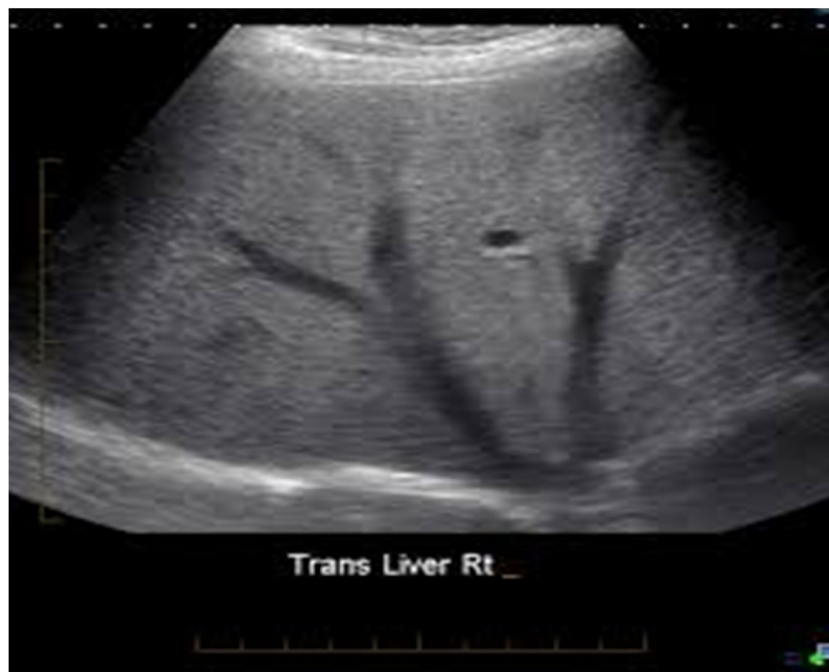

B (12) shows moderate fatty liver case (26).





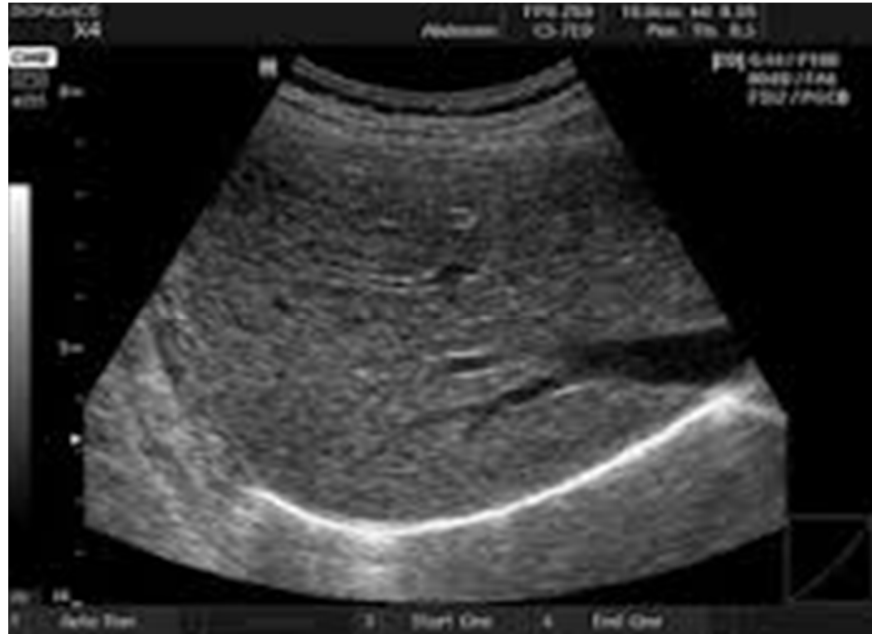

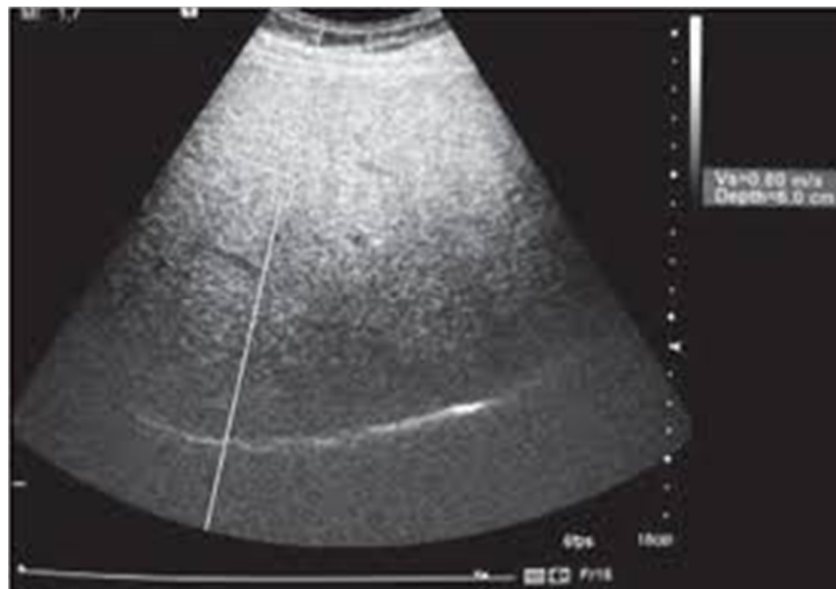

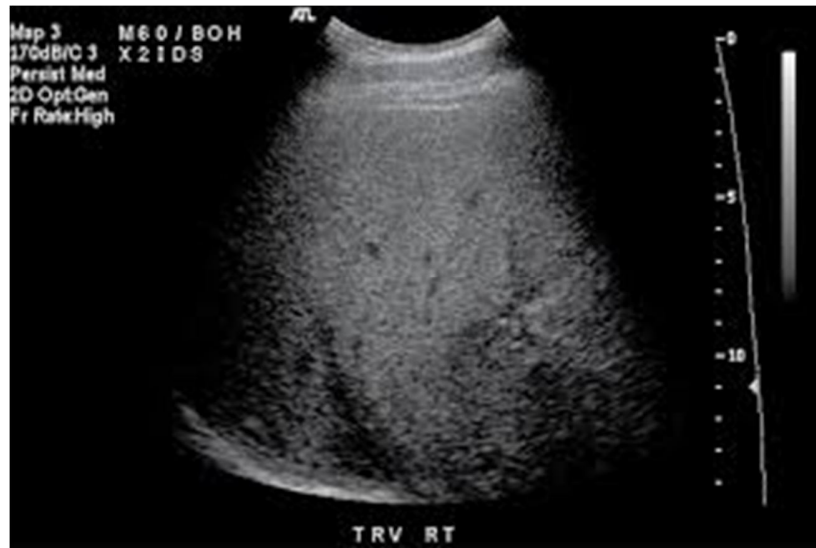

B (15) shows sever fatty liver case (40).



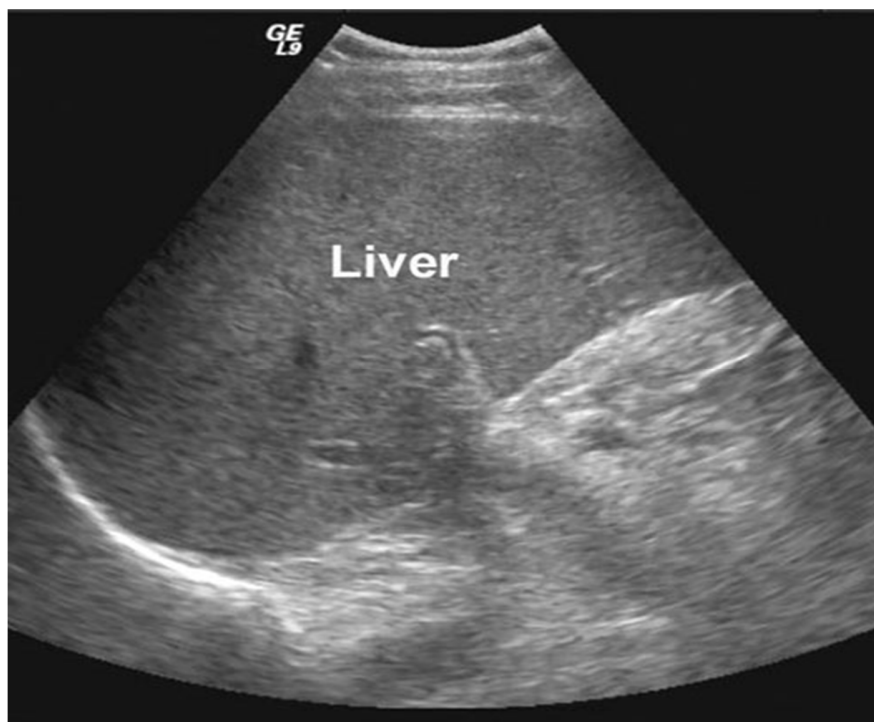

B (16) shows mild fatty liver case (39).