Case (1) Lateral thoracic spine saggitl T2 saggitl T2 axial T1



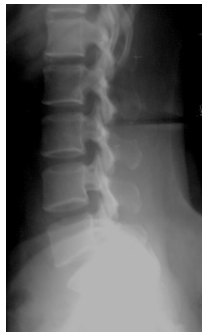

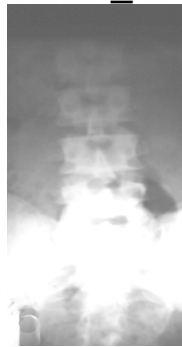

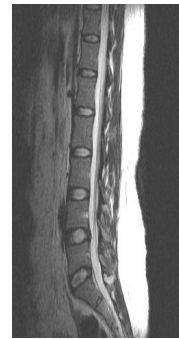

Case (2) lateral lumbar spine AP lumbar spine saggitl T2



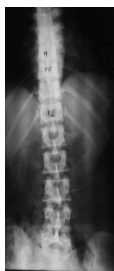

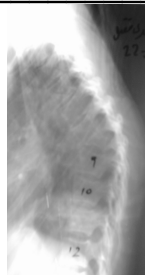

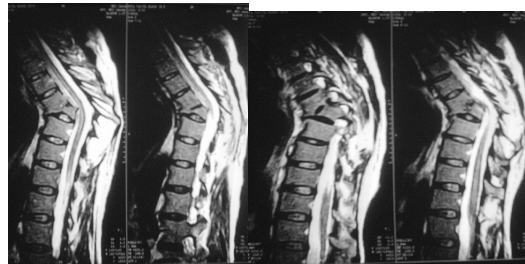

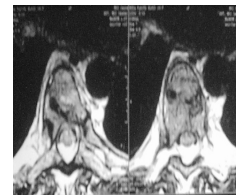

Case 3 AP thoracic spine lateral thoracic spine saggitl T2 axial T2



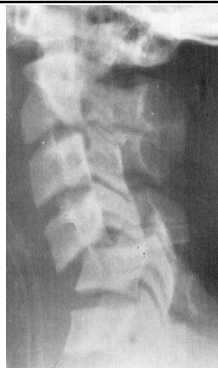

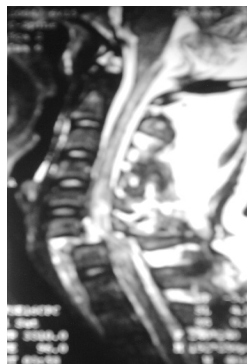

Case 4 lateral cervical spine saggitl T2



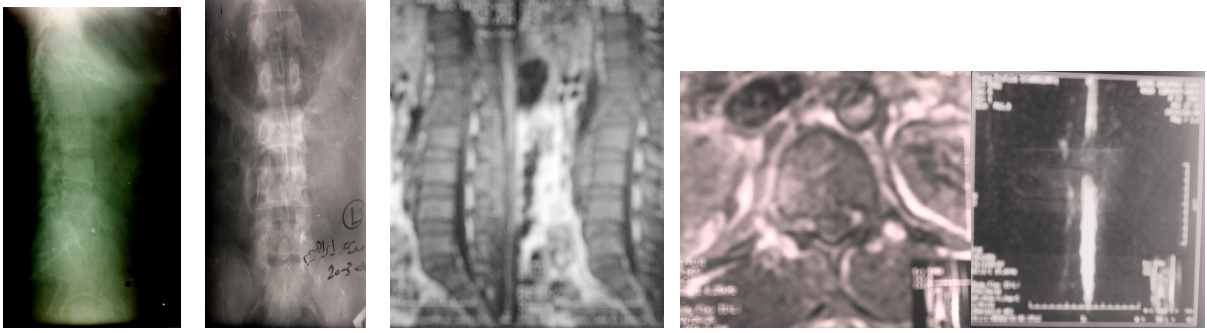

Case 5 Lateral & AP lumbar spine Sagittal T2 Axial T1 MRI myelogram



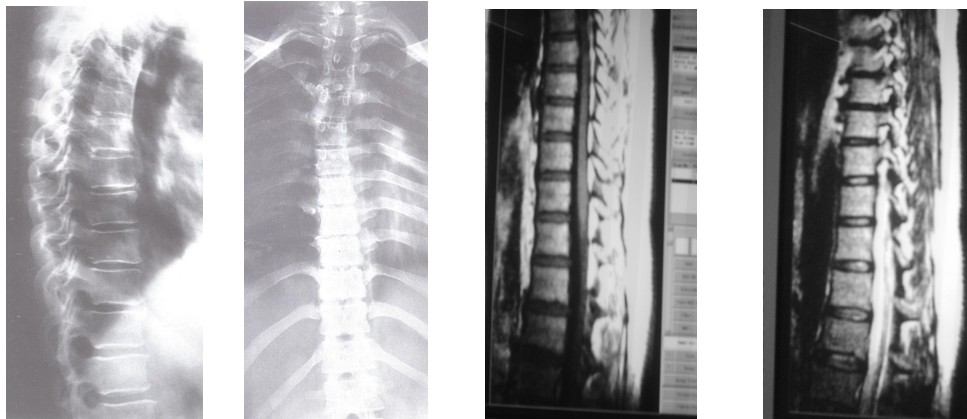

Case 6 AP & lateral thoracic spine sagittal T1 sagittal T2



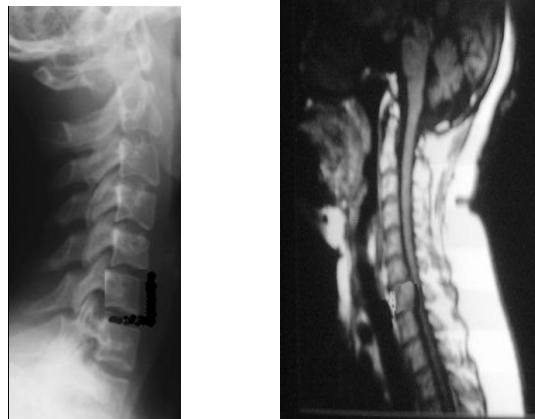

Case 7 lateral cervical spine sagittal T2



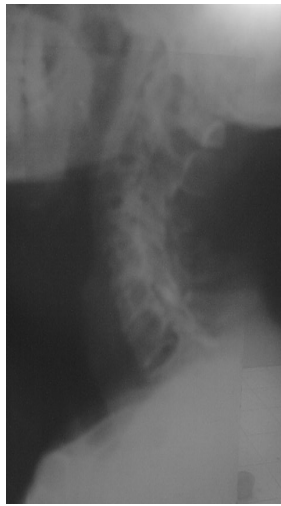

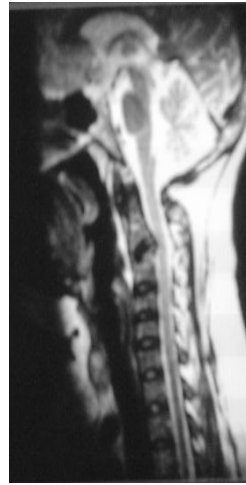

Case 8

lateral cervical spine

sagittal T2

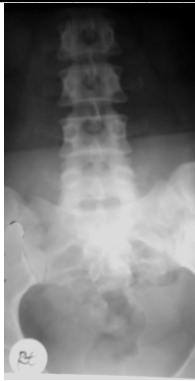

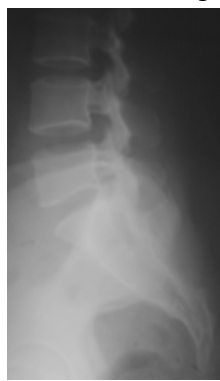

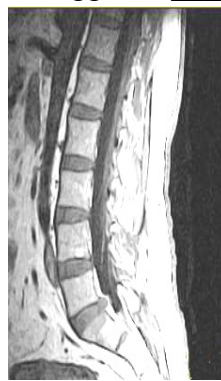

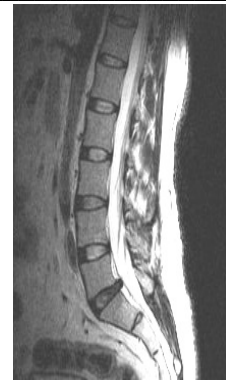

Case 9

AP & lateral lumbar spine

Sagittal T1

Sagittal T2



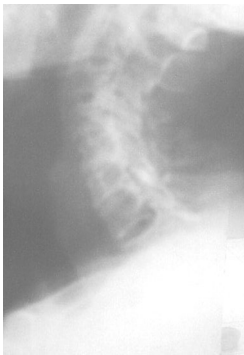

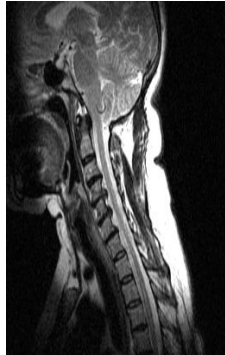

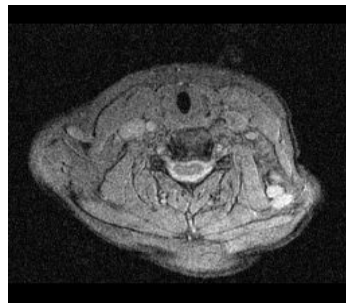

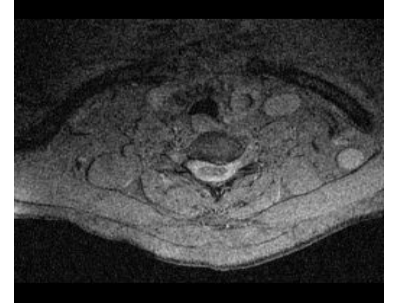

Case 10

lateral cervical spine

Sagittal T2

Axial T2

Axial T2



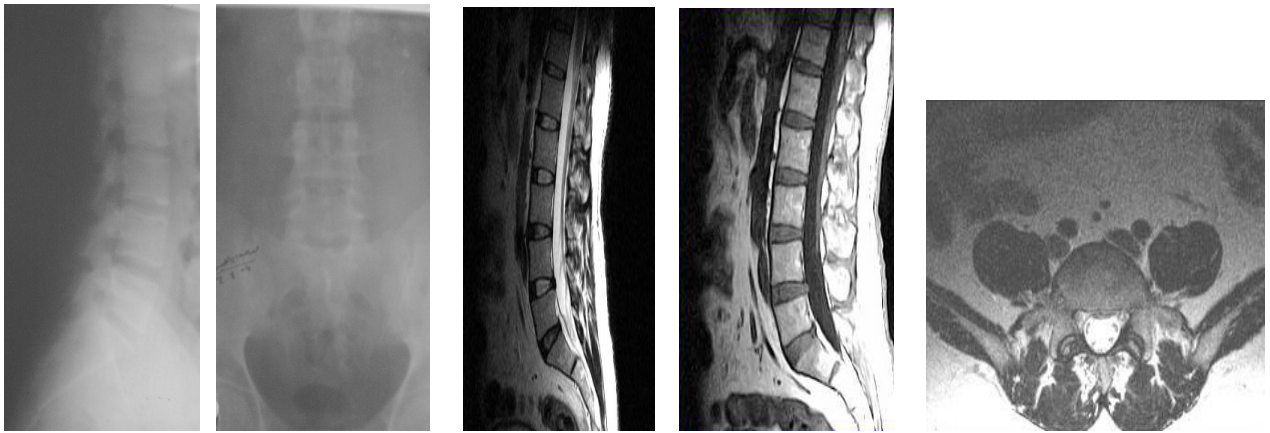

Case 11 AP & lateral lumbar spine

Saggital T2

Saggital T1

Axial T2



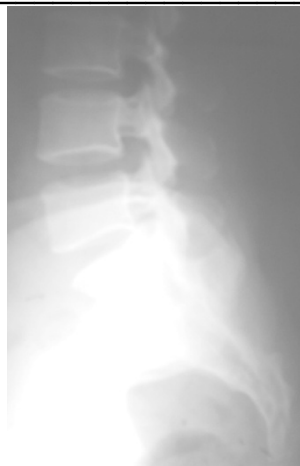

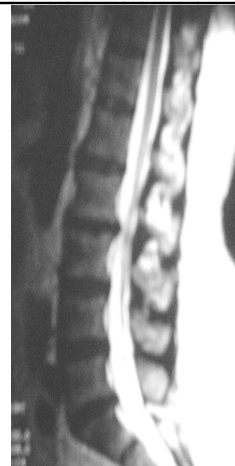

Case 12

Lateral lumbar spine

Saggital T2



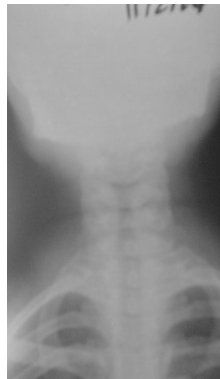

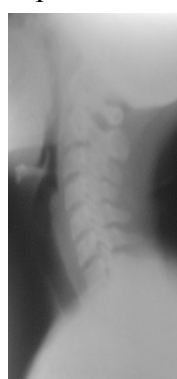

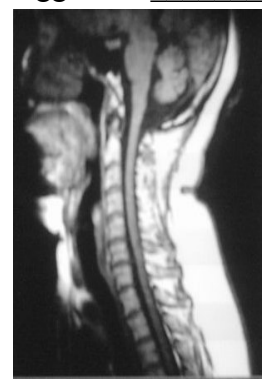

Case 13

AP & lateral cervical spine

Saggital T1



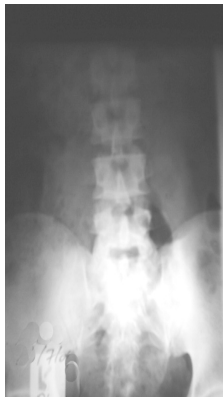

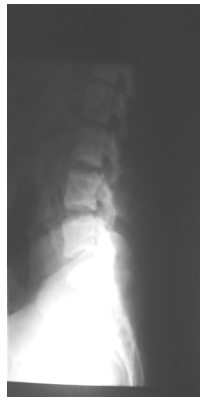

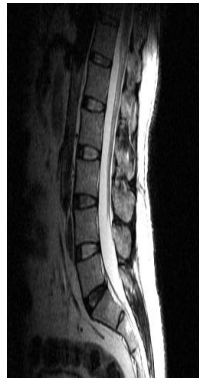

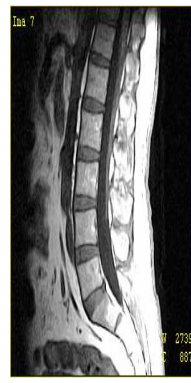

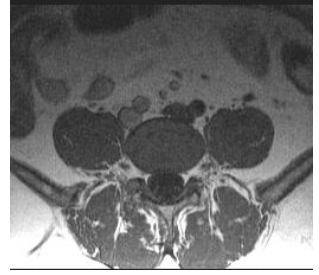

Case 14 AP& lateral lumbar spine SaggitalT2 Saggital T1 Axial T1



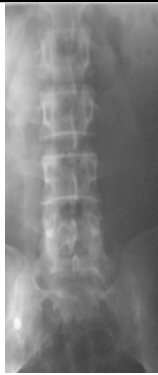

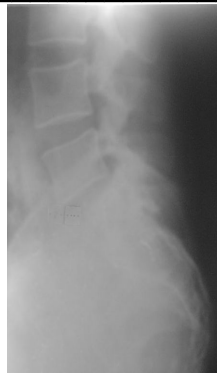

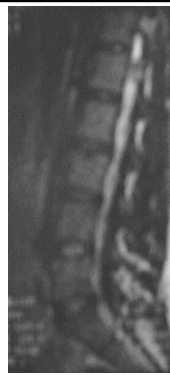

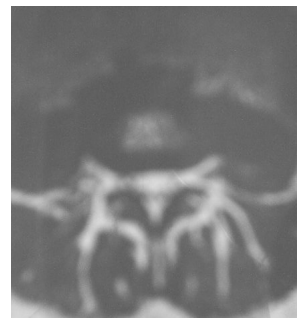

Case 15 AP& lateral lumbar spine SaggitalT2 Axial T2



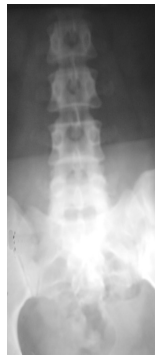

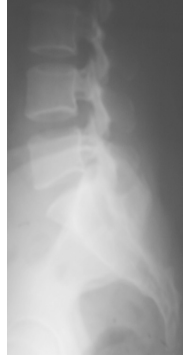

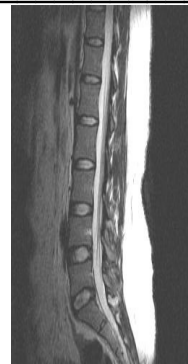

Case 16 AP& lateral lumbar spine SaggitalT2

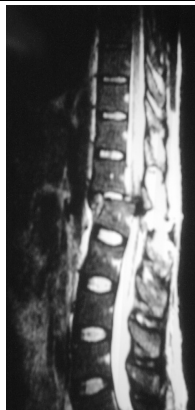

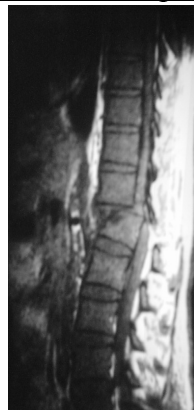

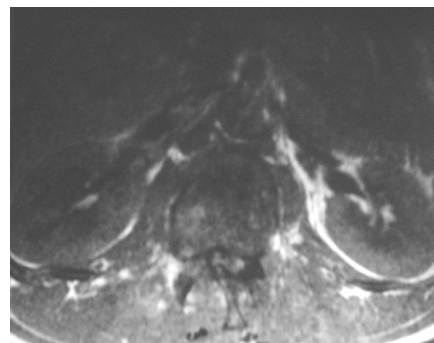

Case 17

SaggitalT2

SaggitalT1

Axial T2



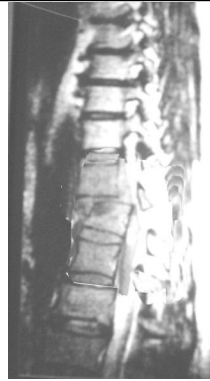

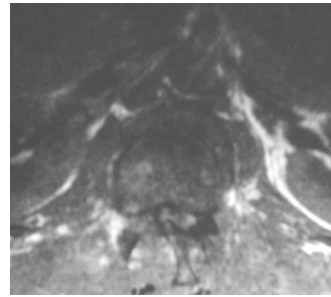

Case 18

SaggitalT2

Axial T2



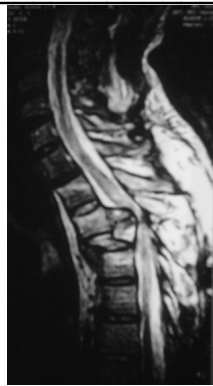

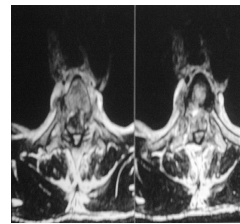

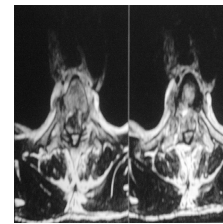

Case 19

SaggitalT2

Axial T2



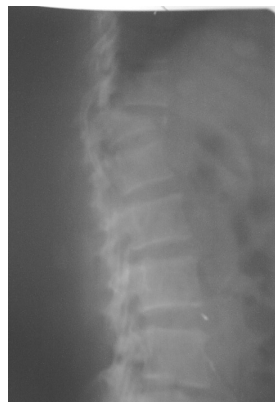

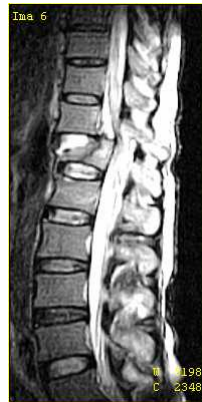

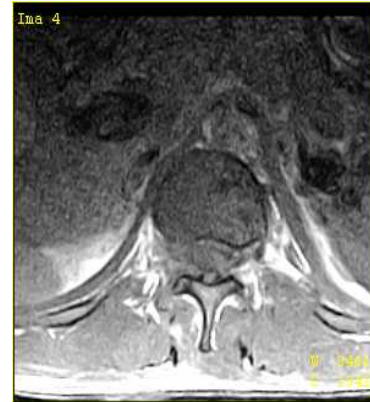

Case 20

Lateral thoracic spine

saggital T2

Axial T2



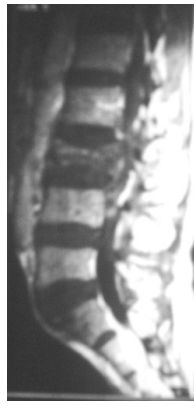

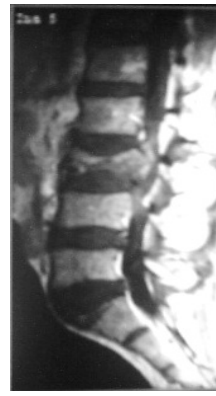

Case 21

Sagittal T1 lumbar spine

Sagittal T1



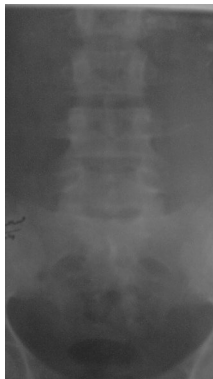

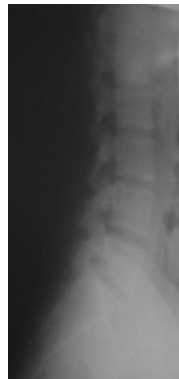

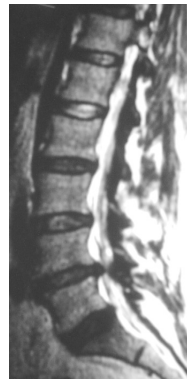

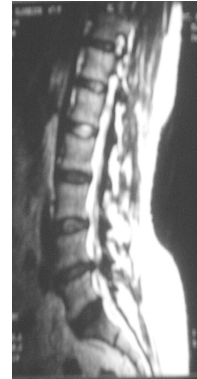

Case 22

AP& lateral lumbar spine

Sagittal T2

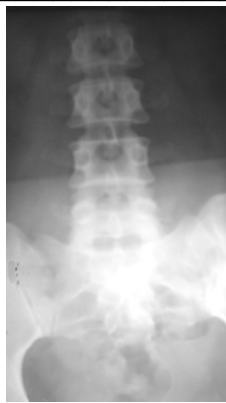

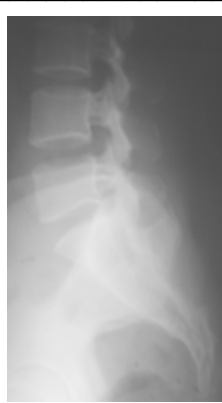

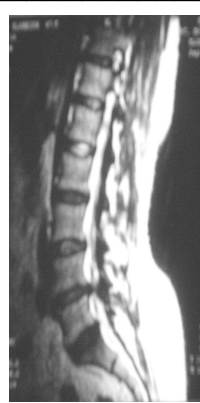

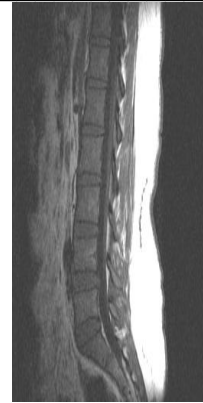

Case 23

AP& lateral lumbar spine

Sagittal T2

Sagittal T1

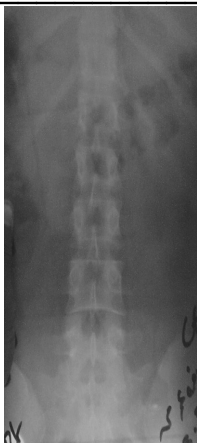

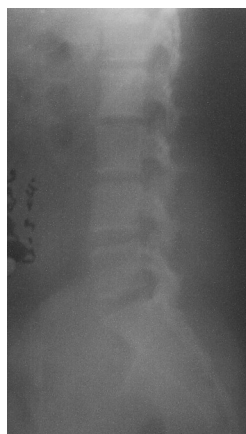

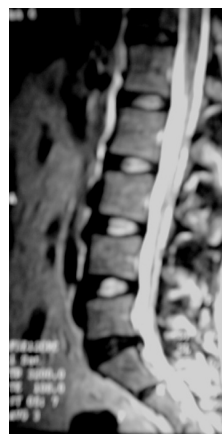

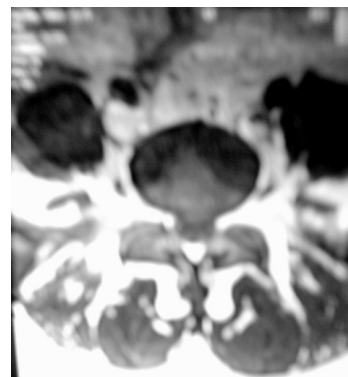

Case 24

AP& lateral lumbar spine

SaggitalT2

AxialT2



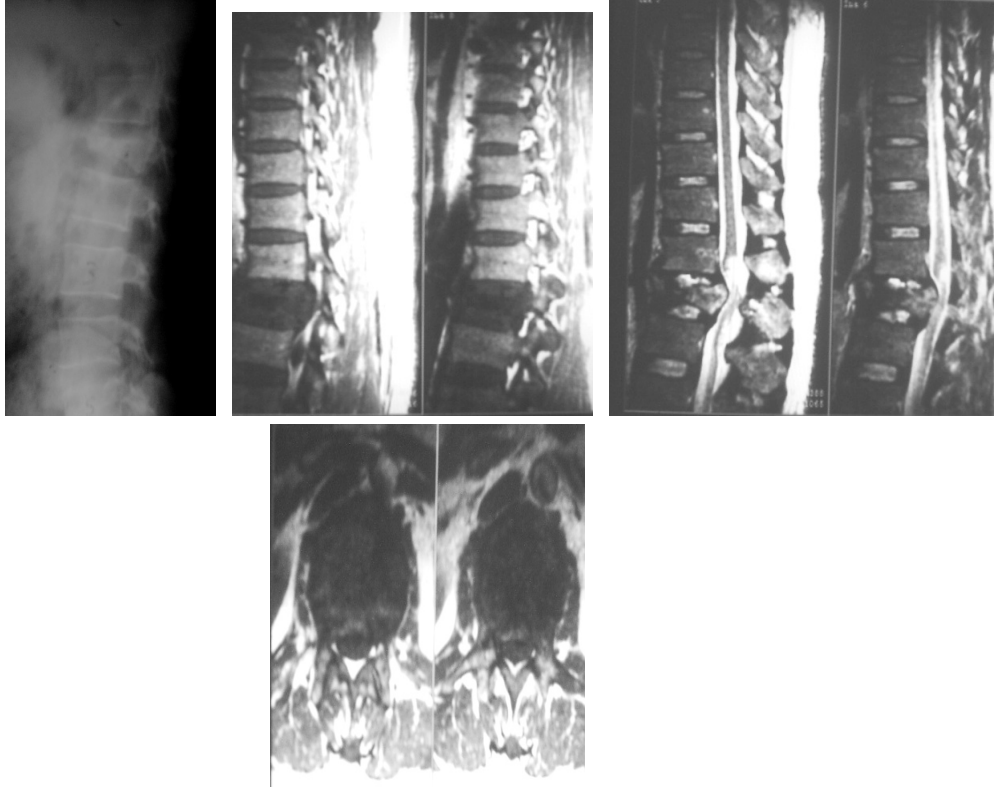

Case 25 Lateral thoracic spine

Saggital T1

Saggital T2

Axial T2



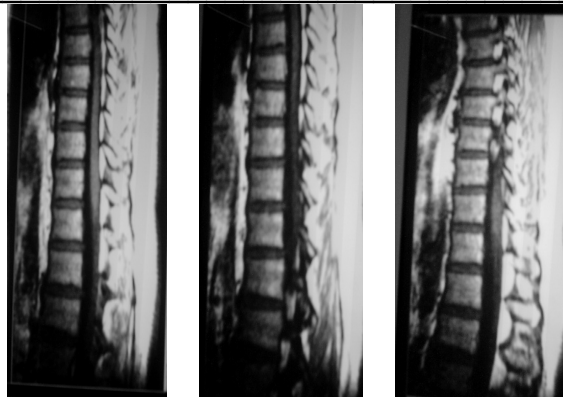

Case 26

Saggital T1



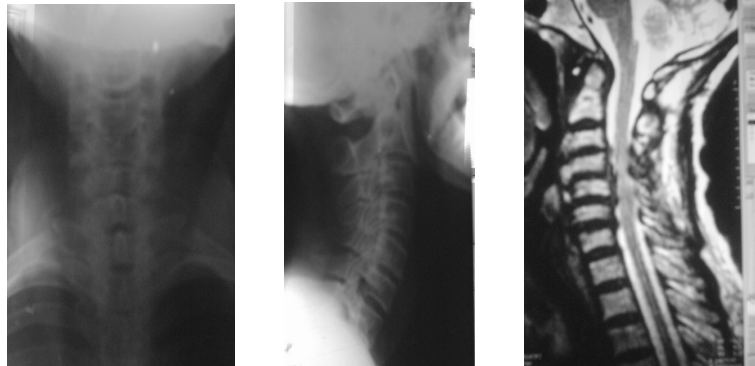

Case 27

AP & lateral cervical spine

SaggitalT2



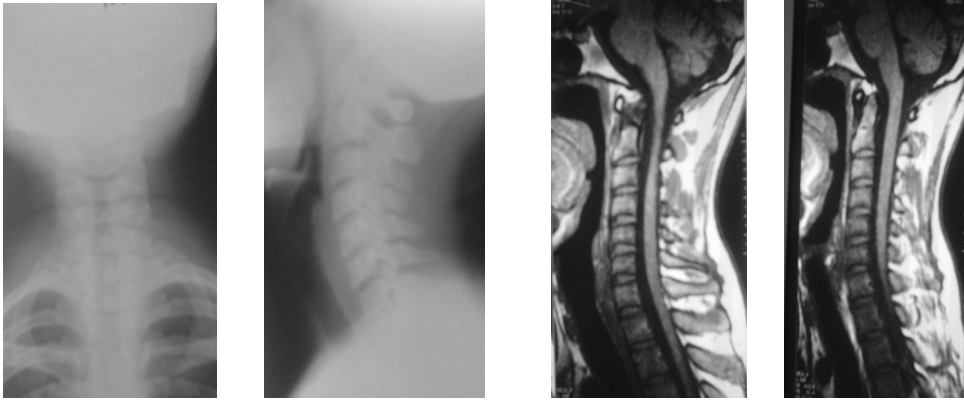

Case28

AP & lateral cervical spine

SaggitalT2



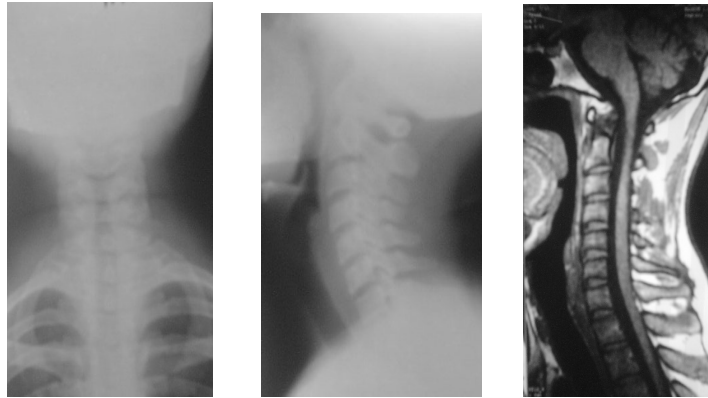

Case 29

AP & lateral cervical spine

SaggitalT2



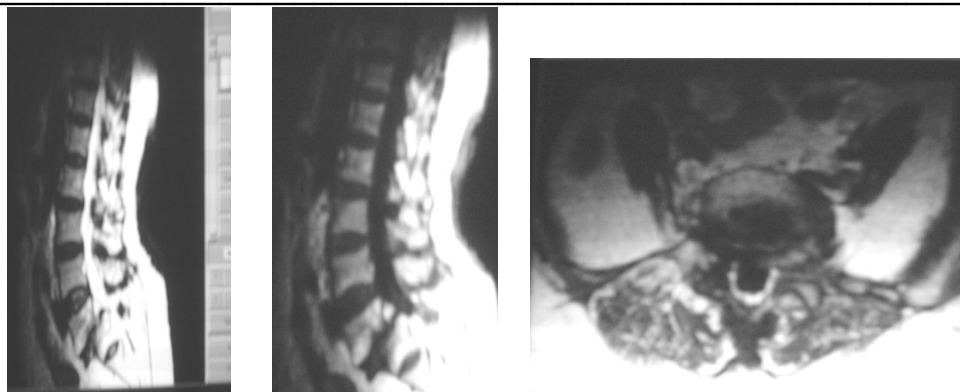

Case 30

SaggitalT2

SaggitalT1

AxialT2