Appendix (2)

Ultrasound images:



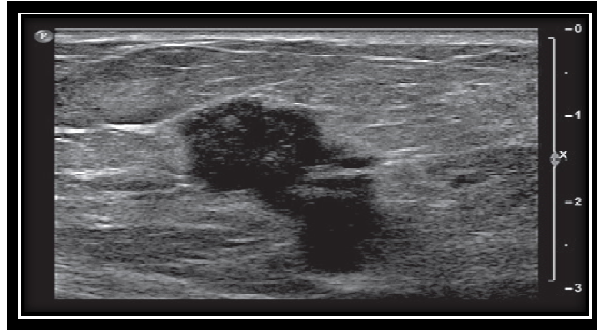

Appendix 1:female 45years US shows malignant solid mass with speculation



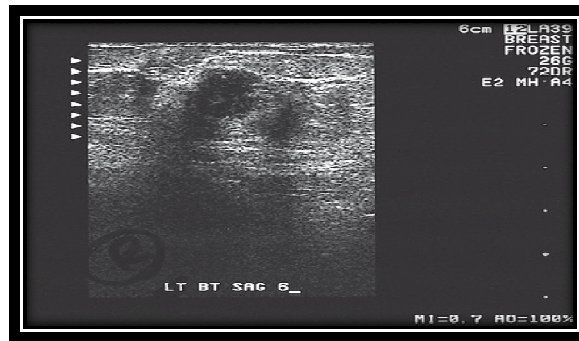

Appendix 2:femal(41)years US shows left breast with heterogeneous texture Ductal Carcinoma in Situ (DCIS)



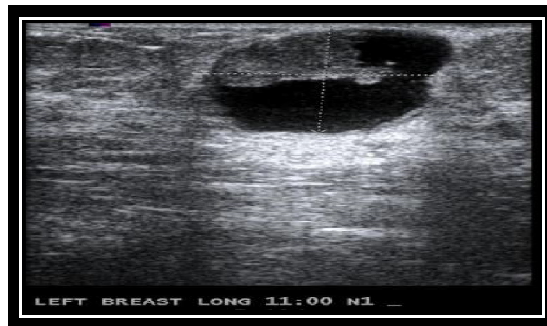

Appendix 3:femal(58)years US shows left breast with (3cm)in length and (2cm)in width Papillary breast carcinoma