## Appendix (2)

### **Images**

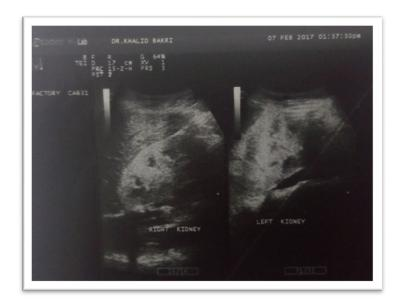

Image No (1)

10 Yrs old male with enlarged echogenic both kidneys (renal parenchymal disease)



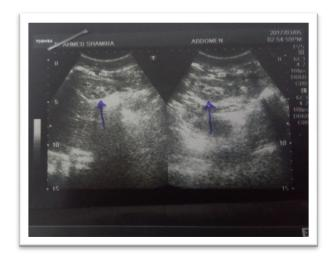

#### Image No(2):-

11 Yrs old male with small echogenic both kidneys (chronic renal failure).



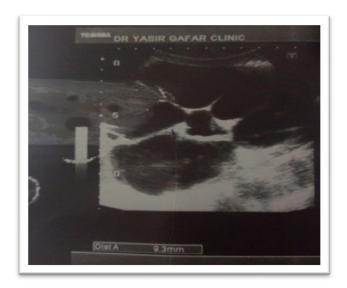

#### Image No (3):-

9 Yrs old male with Lt severe hydronephrosis.



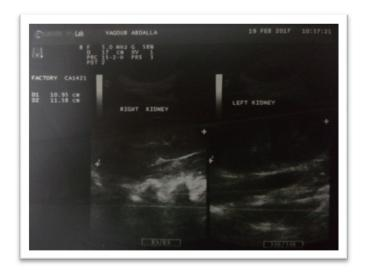

#### Image No (4):-

7 Yrs old male enlarged hypoechoic kidney.



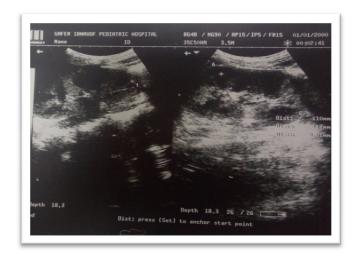

#### Image No(5):-

12 Yrs old male with acute renal failure.



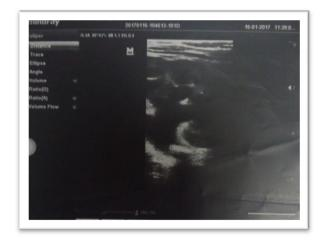

### Image No(6):-

1 yr old female with Lt kidney showed PUJ stone with moderate hydronephrosis.



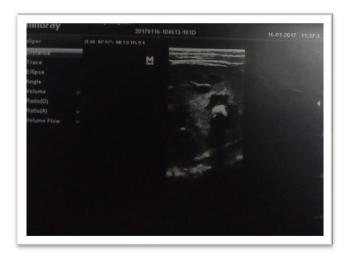

# ImageNo(7):-

1 Yr old female with Rt kidney showed mid renal stone.